



Version 3

Station 1 : Depressed Comminuted Fractures of The Vault of The Skull (Picture)

Q1) Mention the diagnosis ?

Q2) Mention the causative instrument ?



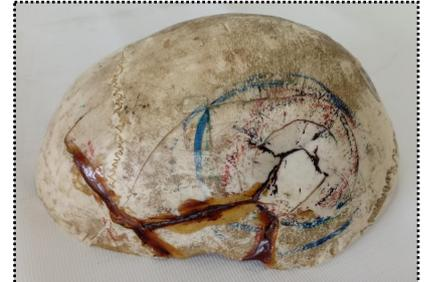

Station 2 : Exit Wound in The Skin Caused by a Bullet (Picture)

Q1) Identify the injury ?



Station 3 : Pathological Intracerebral Hemorrhage

Q1) Mention the diagnosis ?

Q2) Mention the cause of death ?



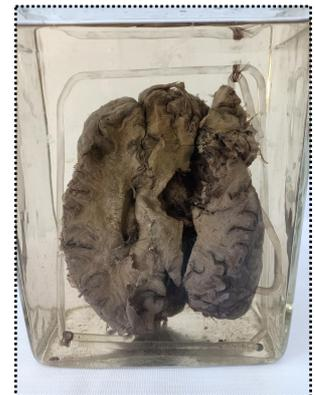

Station 4 : Shots from a Non-Rifled Weapon

Q1) Mention the diagnosis ?

Q2) Mention the cause of death ?



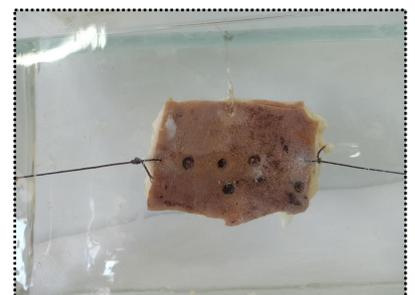

Version 3 (Cont..)

Station 5 : Death Certificate

A 25-year-old male presented to the emergency hospital with a history of suicidal ingestion of an insecticide compound. He had profuse chest secretions. Two hours later he became cyanosed and died although adequate supportive care. Lab showed severe hypoxemia and hypercapnia. Autopsy revealed severe pulmonary edema.

Q1) Write the death certificate?

Station 6 : Wound Report

Q1) Write a wound report ?



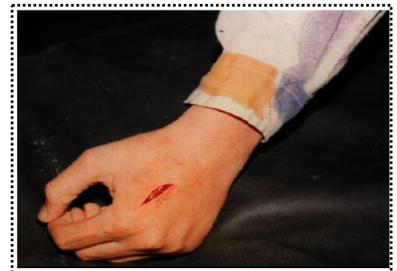

Station 7 : Skull Aged Above 12 Years & Below 18-25 Years (Picture)

Q1) Identify the age?



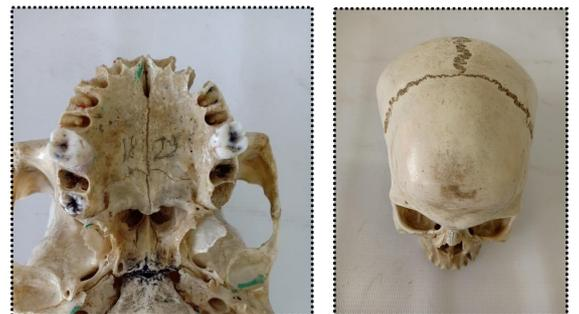

Station 8 : Antemortem Cut Wound in The Scalp (Picture)

Q1) Mention time and cause of death ?

Q2) Mention the causative instrument?



Version 3 (Cont..)

Station 9 : Ankle X-ray (Female specimen)

Q1) Identify the age of this female specimen ?



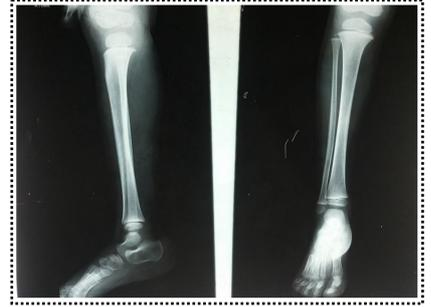

End of Version 3



Version 5

Station 1 : Cut Fracture of The Vault of The Skull with Trephine Operation (Picture)

Q1) Mention the diagnosis ?

Q2) Mention the cause of death ?



Station 2 : Exit Wound in The Skin Caused by a Bullet (Picture)

Q1) Identify the injury ?



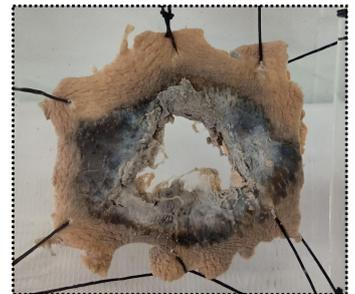

Station 3 : Extradural Haematoma & Trephine Operation (Picture)

Q1) Mention the diagnosis ?

Q2) Mention the time of death ?



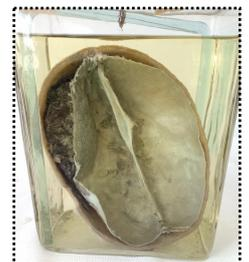

Station 4 : Far Inlet in The Skin Caused by a Bullet (Picture)

Q1) Mention the direction of firing ?

Q2) Mention the cause of death ?



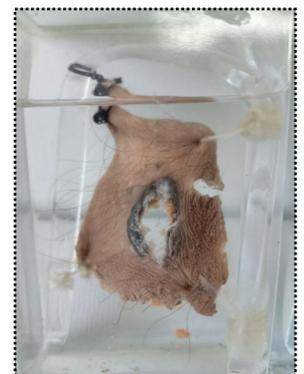

Version 5 (Cont..)

Station 5 : Death Certificate

A 40-year-old male was admitted to the hospital with several stab wounds in the abdomen. He was shocked with blood pressure 60/40 mmHg. He died on the same day. Autopsy revealed severe intra-abdominal hemorrhage with splenic injury.

Q1) Write the death certificate?

Station 6 : Wound Report

Q1) Write a wound report ?



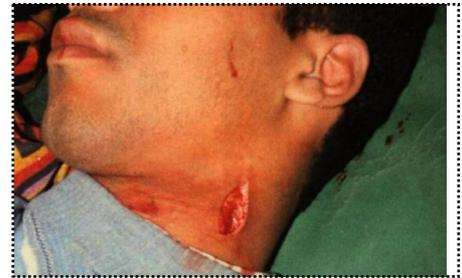

Station 7 : Mandible aged above 18 years (Picture)

Q1) Identify the age?



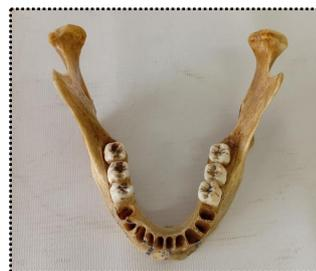

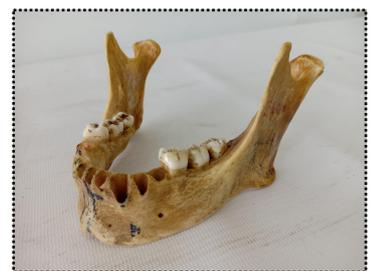

Station 8 : Antemortem Contused Wound in The Scalp (Picture)

Q1) Describe edges and angles of this wound ?

Q2) Mention the cause of death ?



Version 5 (Cont..)

Station 9 : Wrist X-ray (Female specimen)

Q1) Identify the age of this female specimen ?



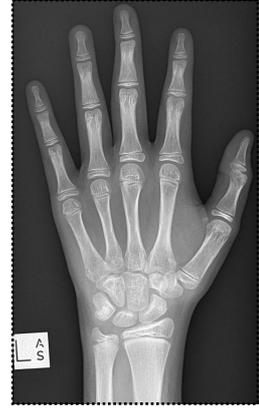

End of Version ...

كل الشكر لزمائلنا اللي جمعوا الامتحان