Lateral ventricle
(cavity of cerebral hemisphere)

Interventricular foramina
(connecting lateral and third ventricle)

Third ventricle (cavity of diencephalon)



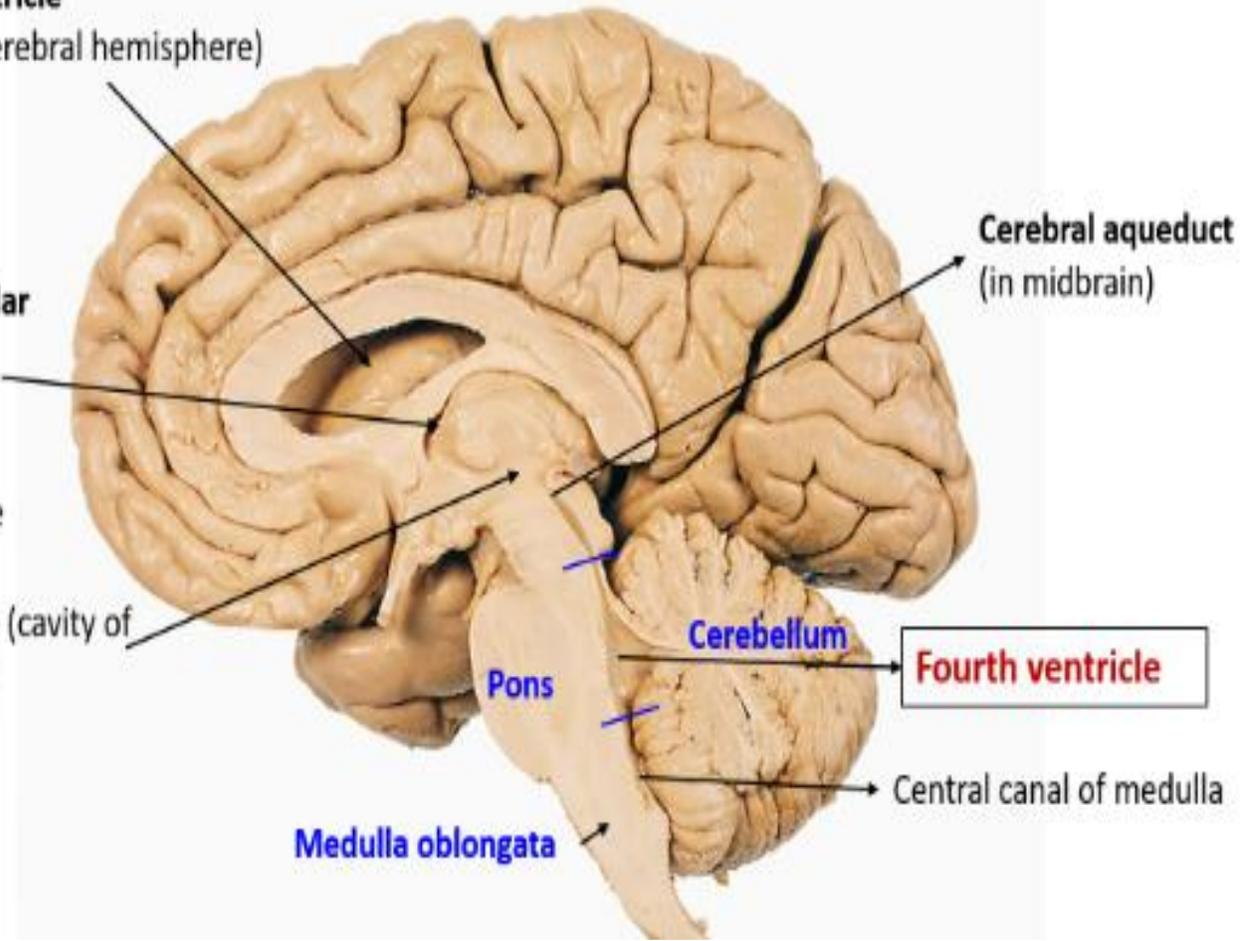

Cerebral aqueduct
(in midbrain)

Fourth ventricle

Central canal of medulla

Cerebellum

Pons

Medulla oblongata

