



# Anatomy of the Male & Female Genital Systems

Department of human Anatomy and Embryology  
Faculty of Medicine  
Mansoura National University, Egypt

M N U





# Intended Learning Outcomes (ILOs)

- 1. Identify the components of the male genital system.**
- 2. Identify the components of the female genital system.**



# Agenda

- 1. What are the components of the male genital system?**
- 2. What are the components of the female genital system?**



# Male Genital System



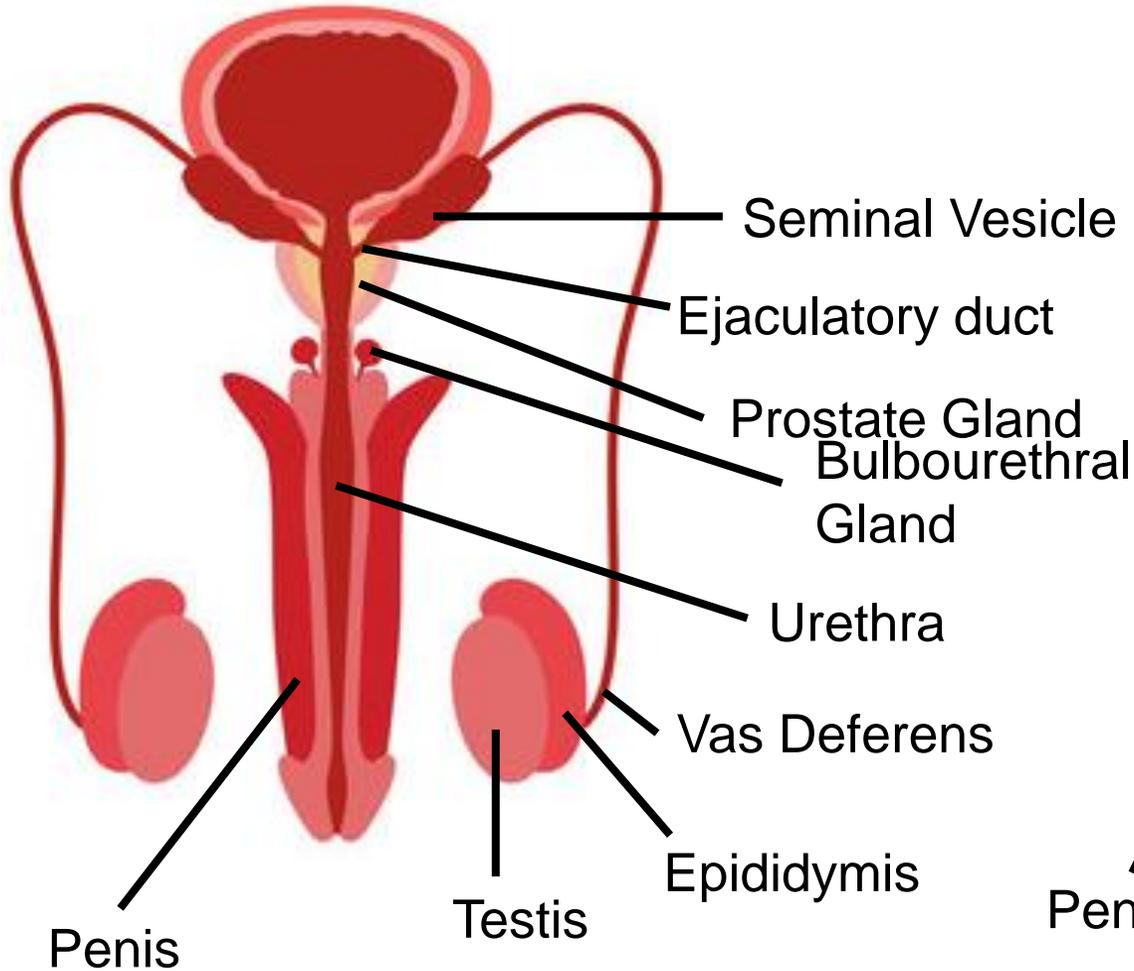

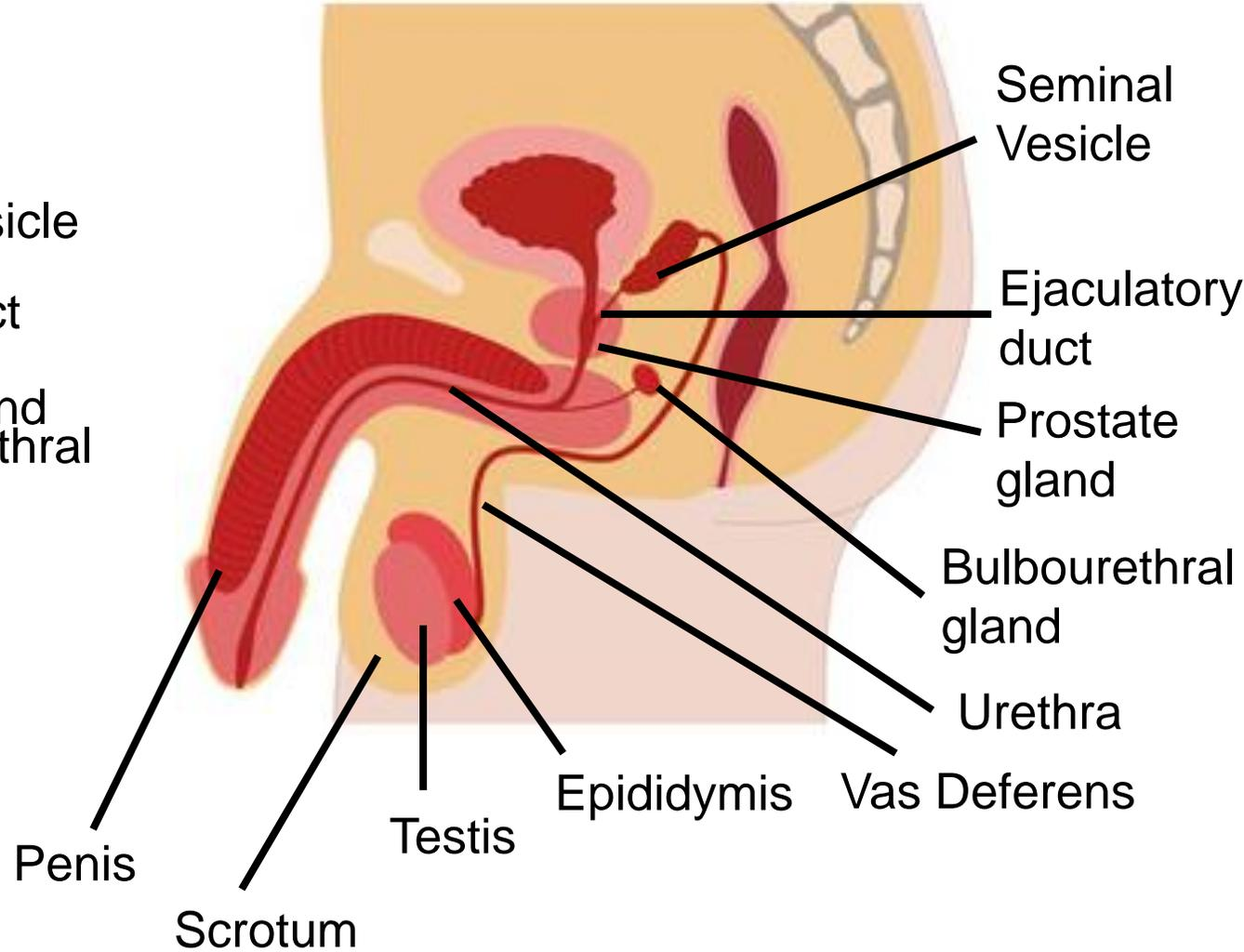

# Testis Coverings



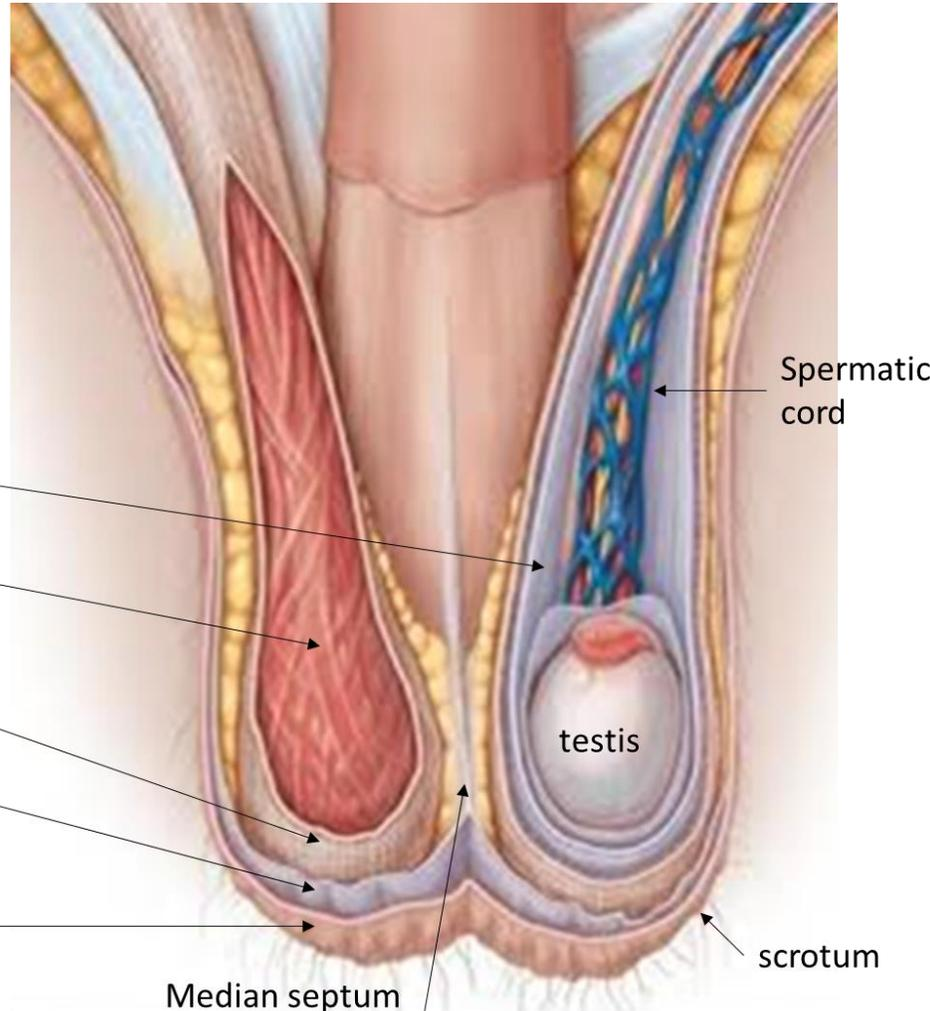

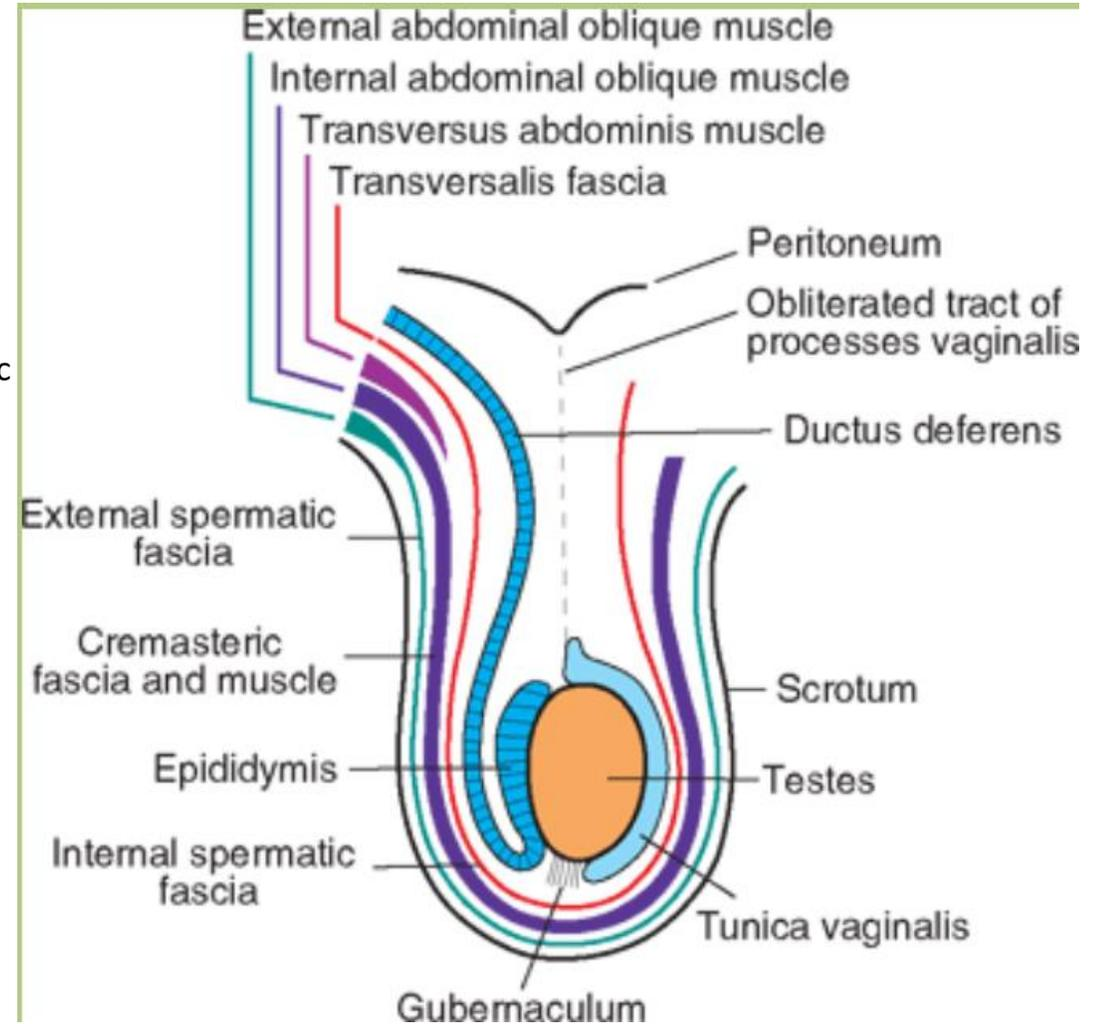

# Testis Coverings



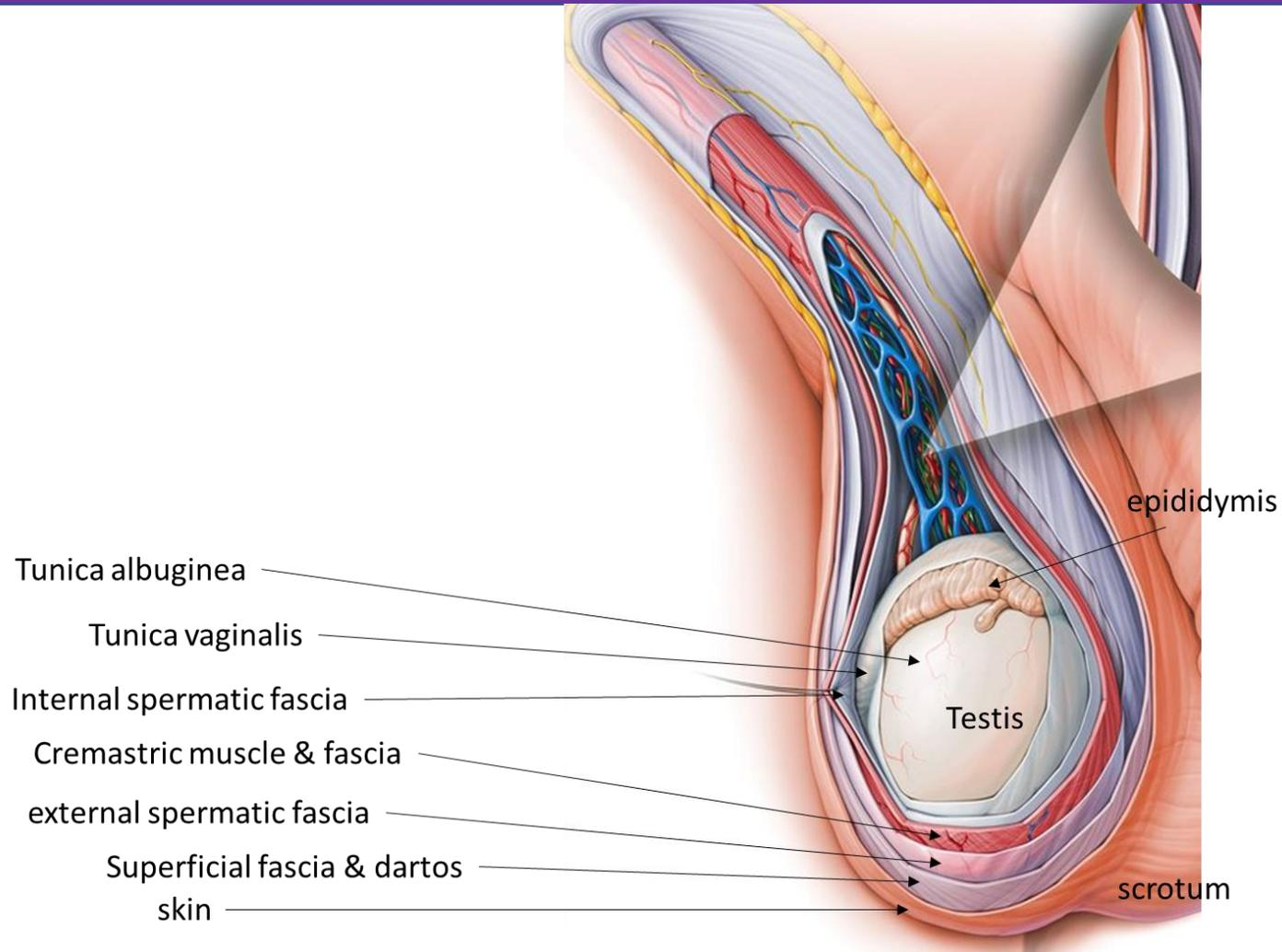

# Spermatic Cord



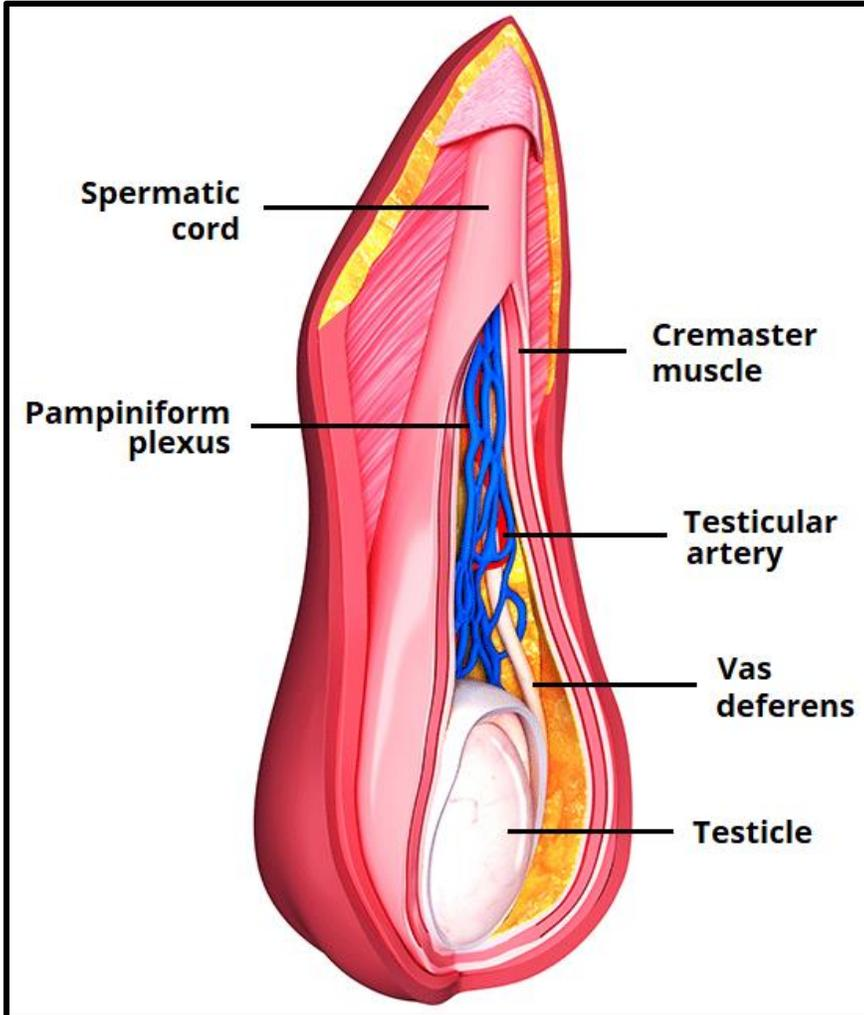

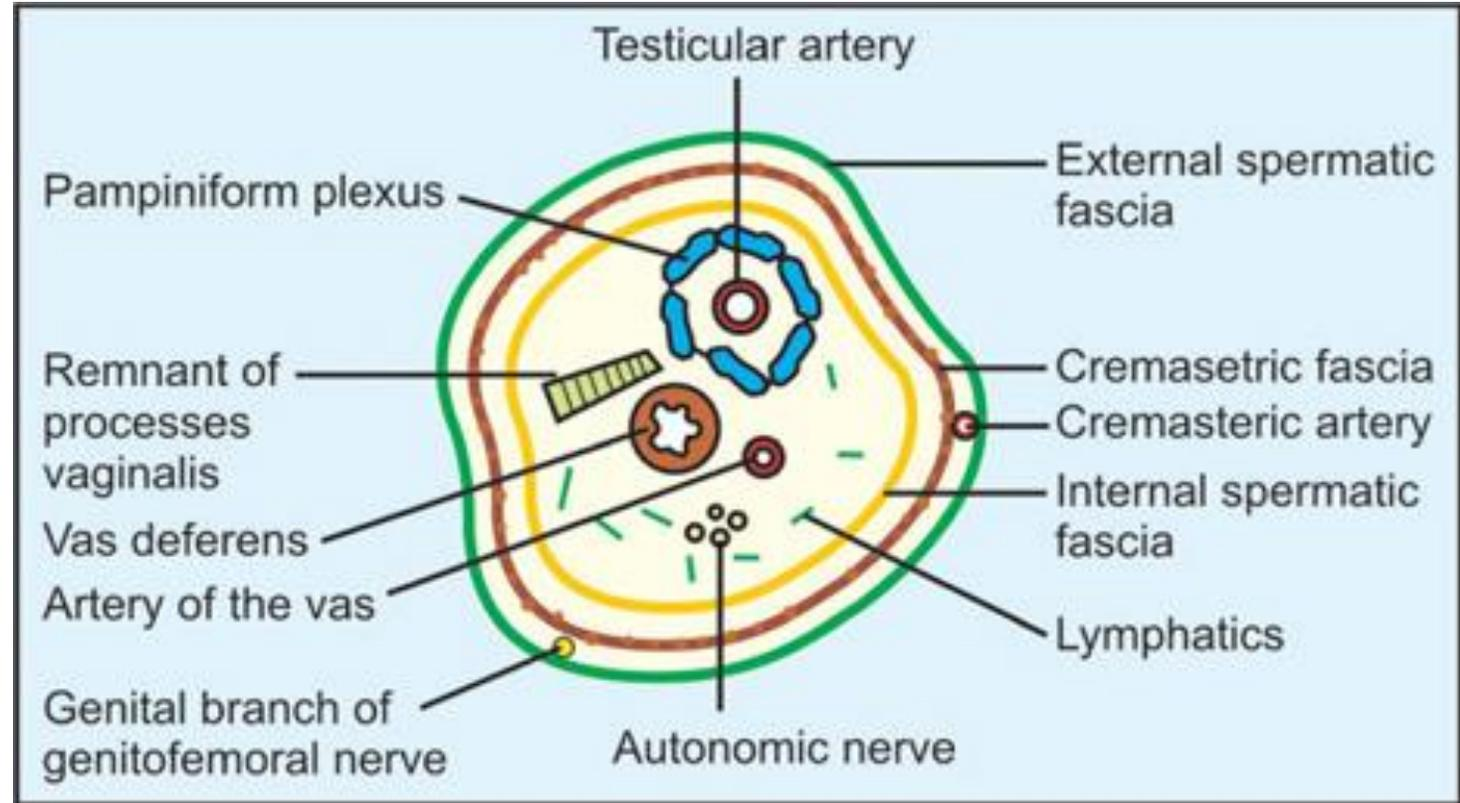

# Epididymis & Vas Deferens



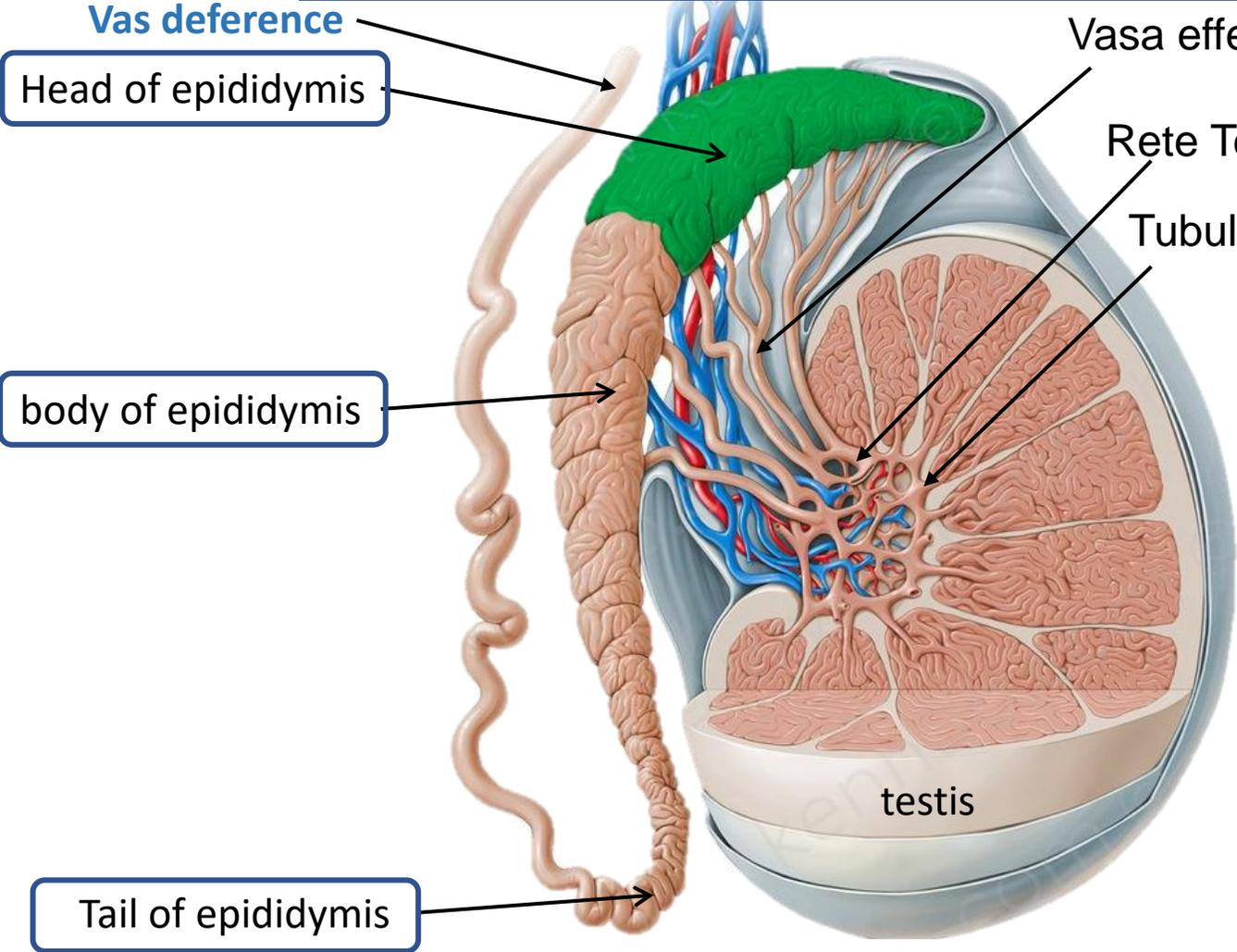

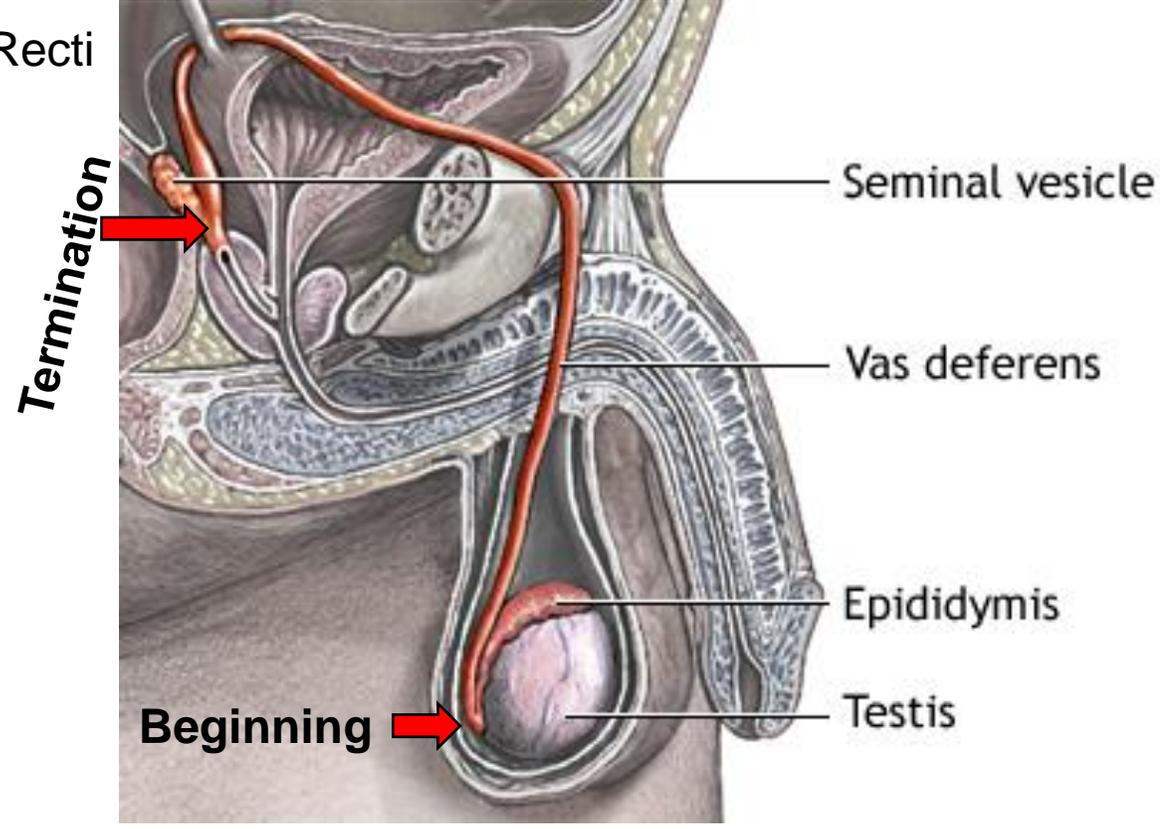

# Seminal Vesicle & Prostate



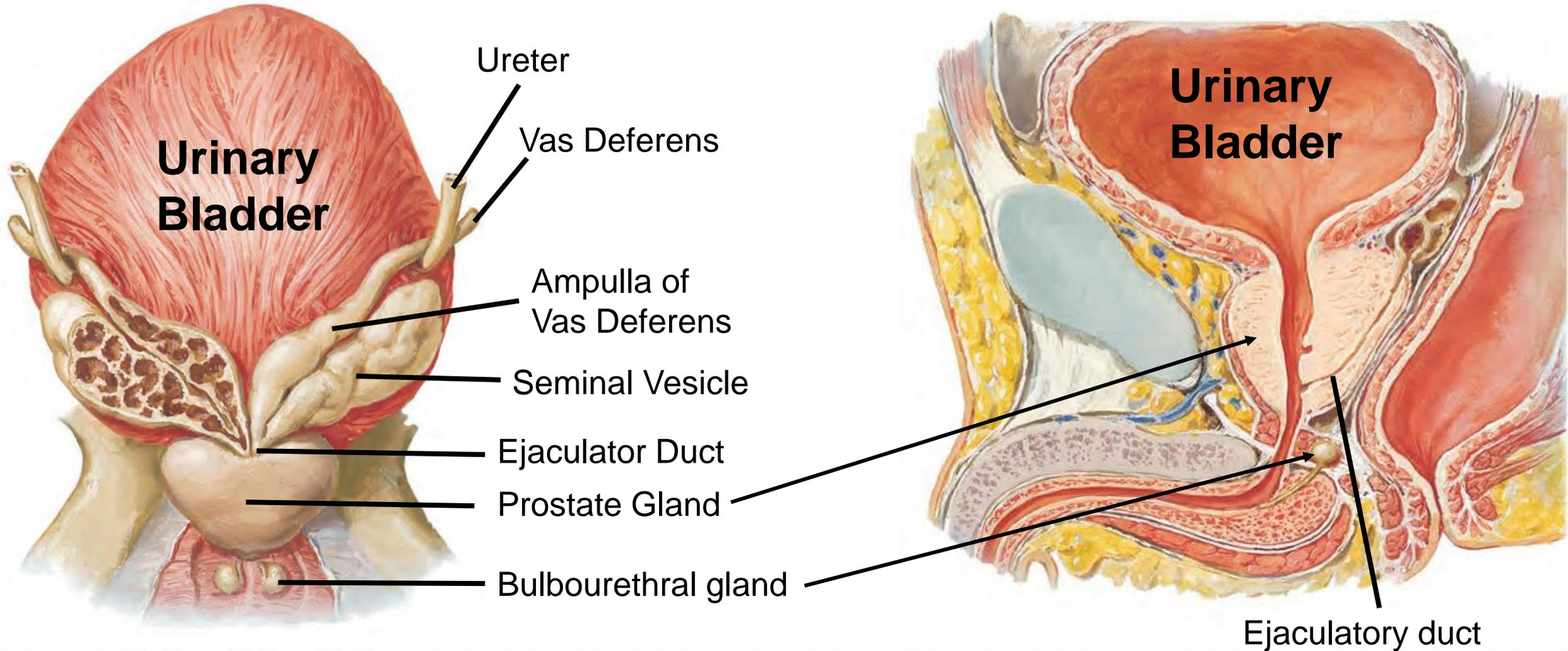

# Prostate



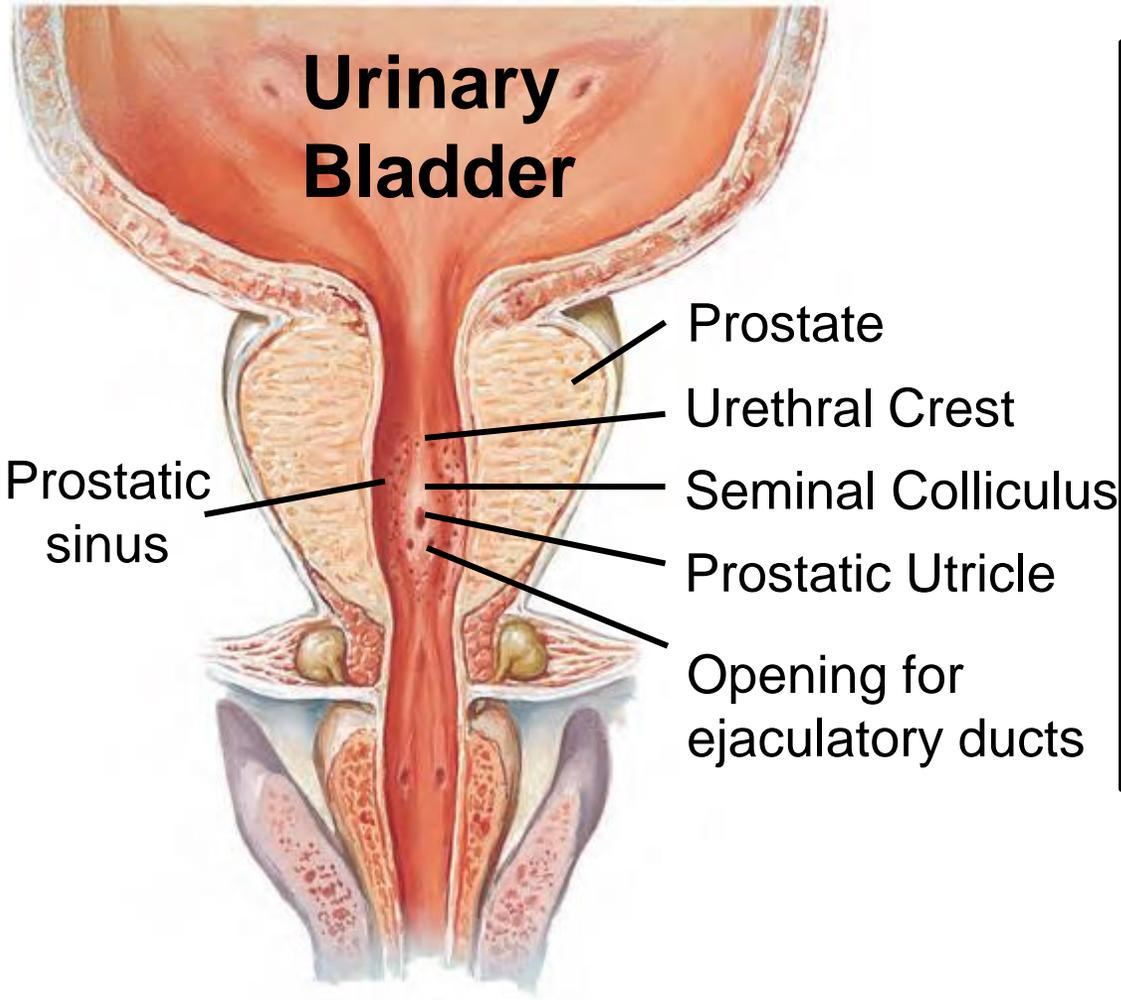

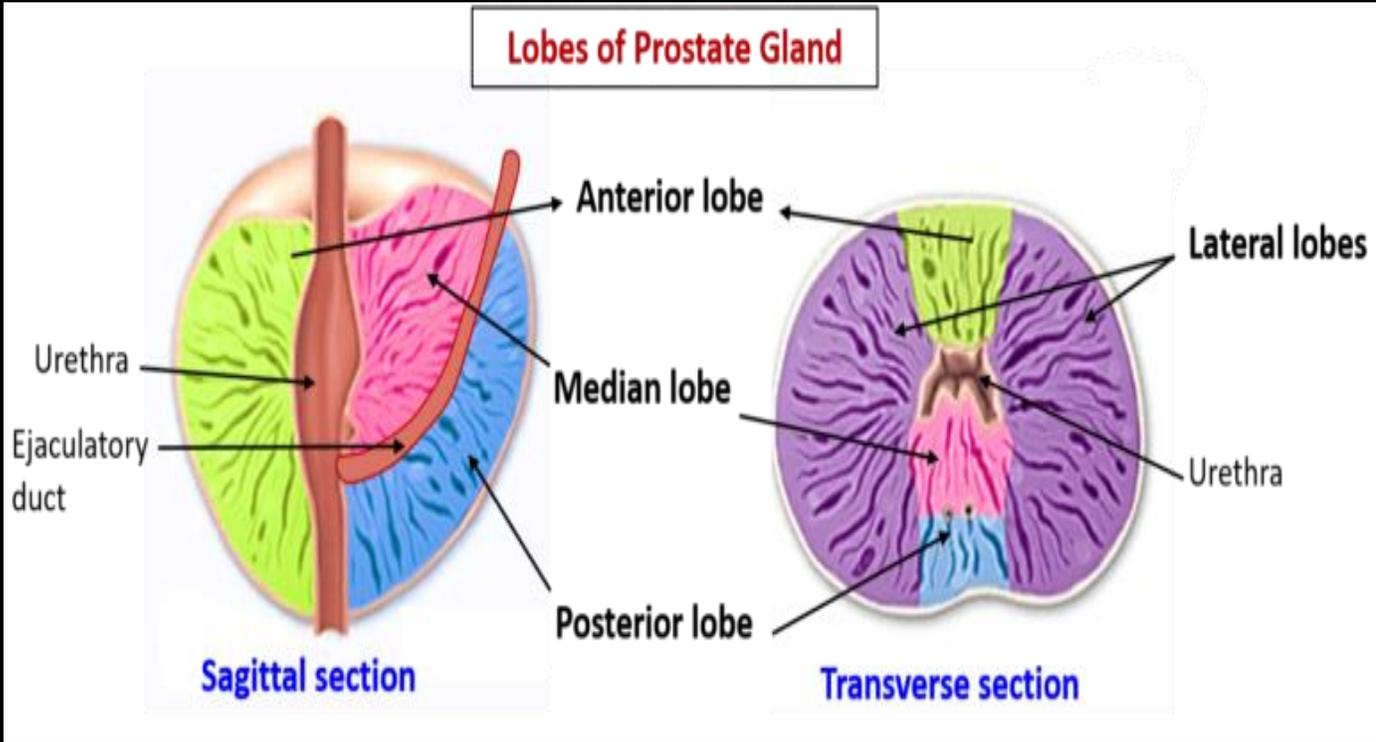

# Penis



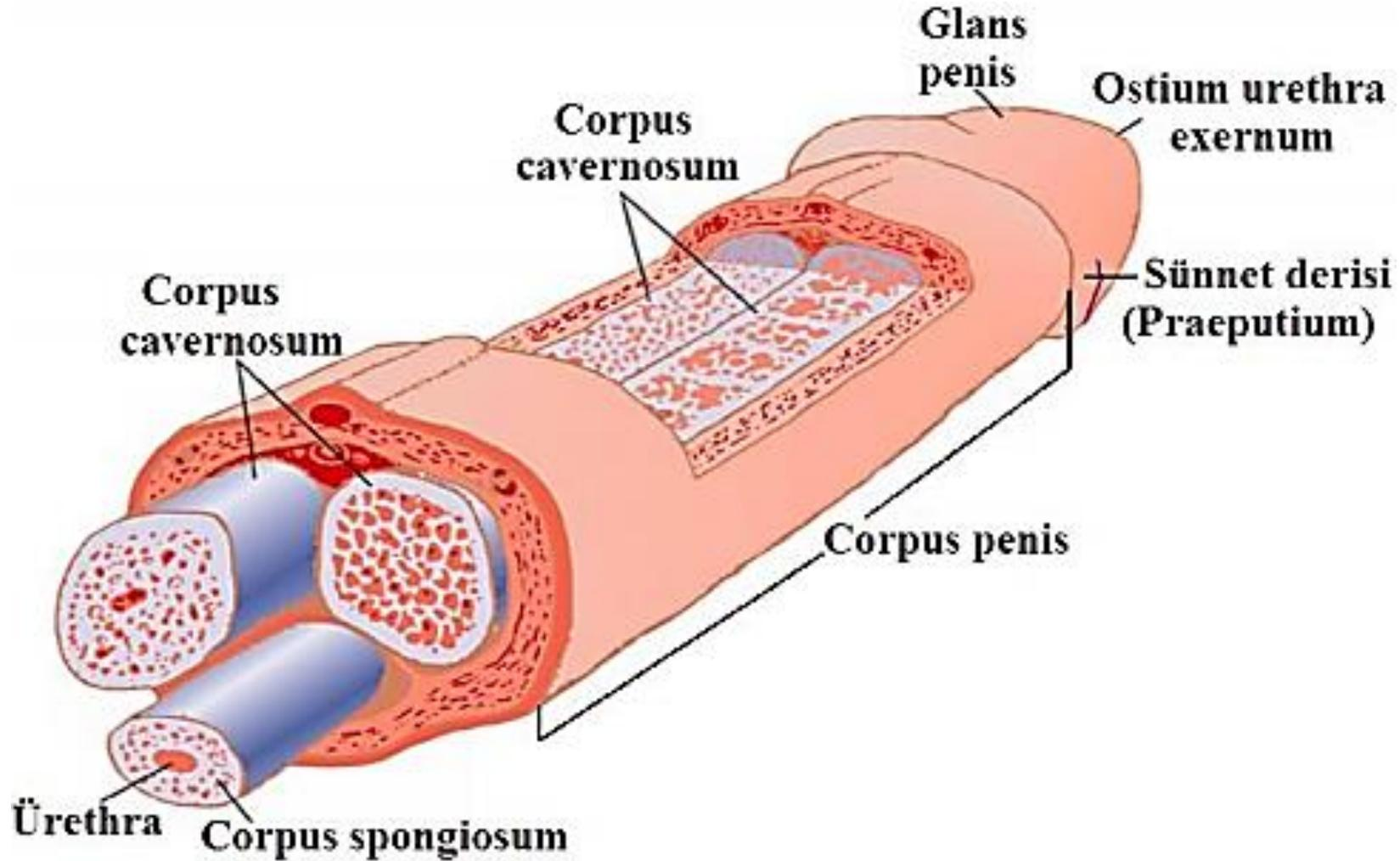

# Female Genital System



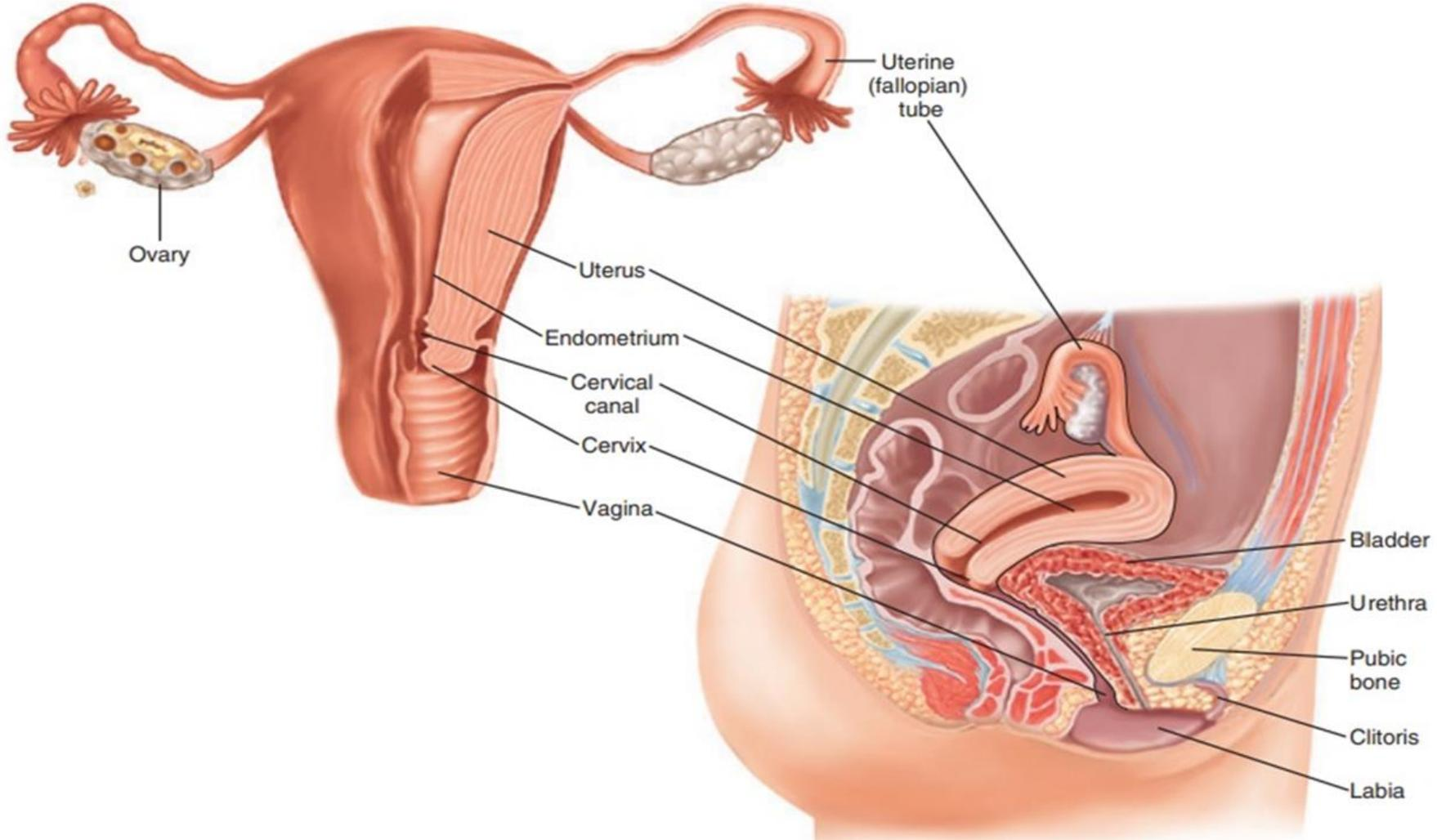

# External Genitalia (Vulva)



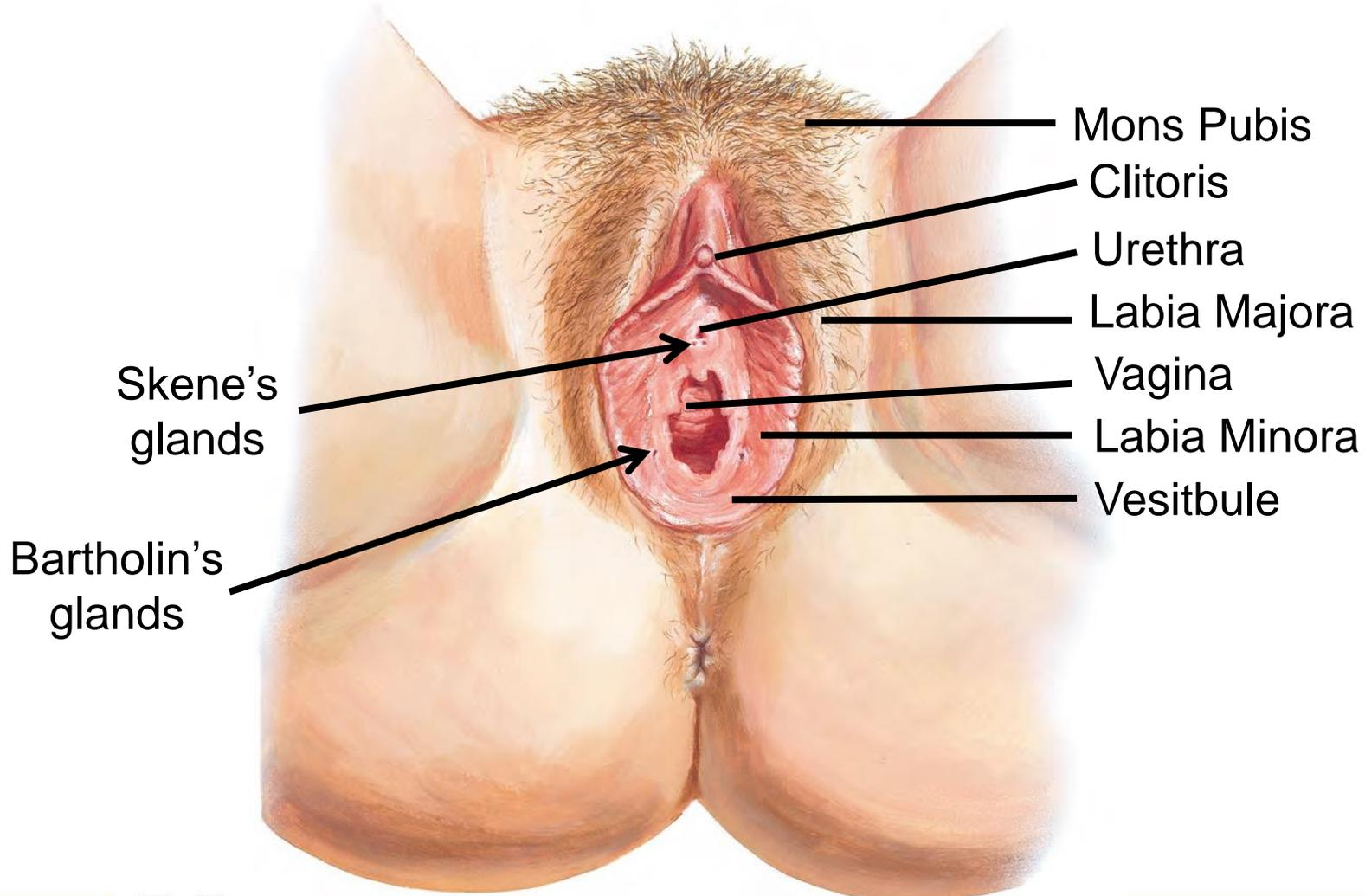

# Ovaries



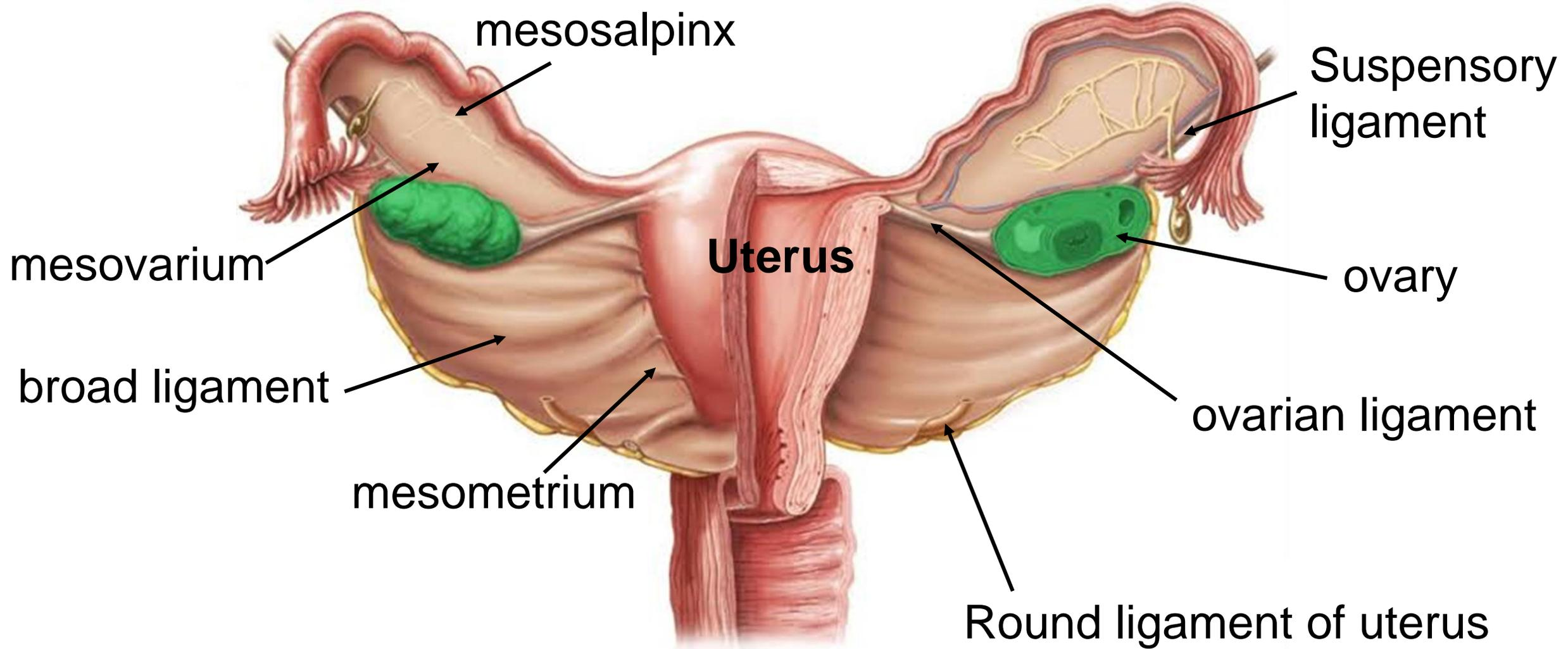

# Fallopian Tubes



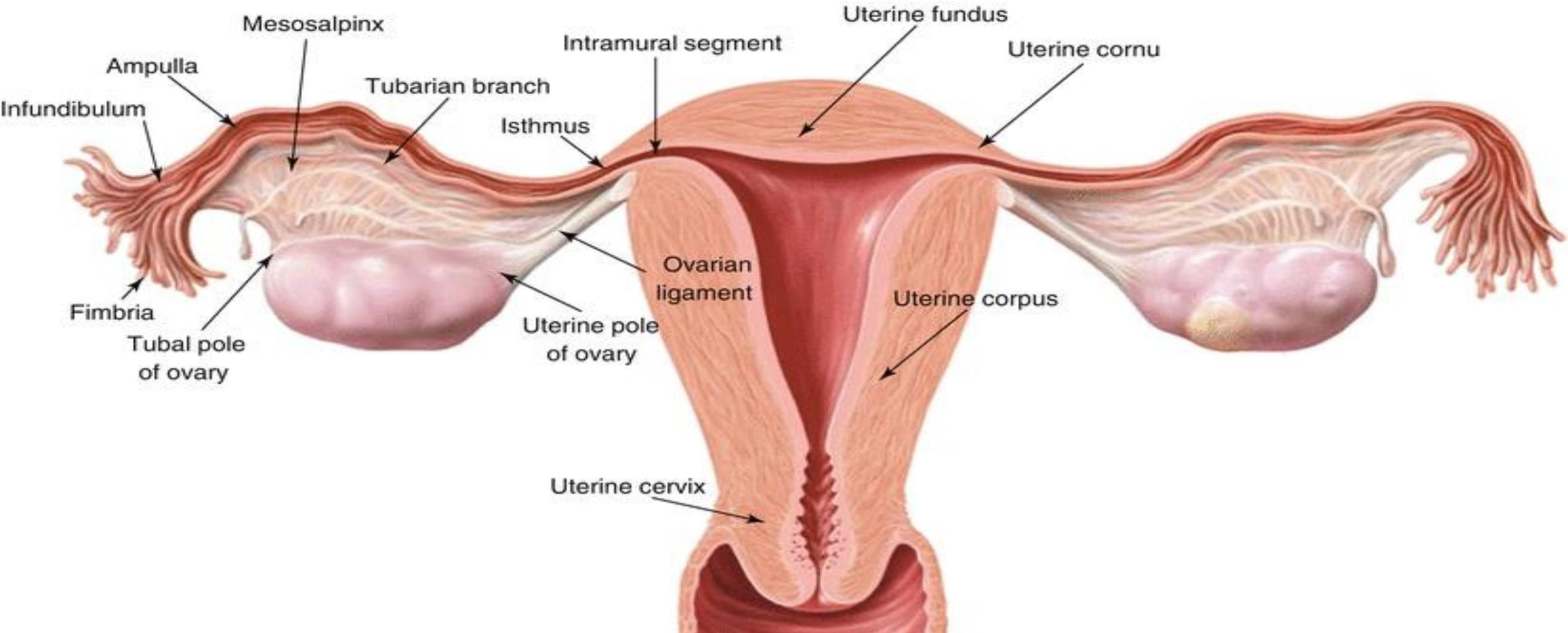

# Uterus



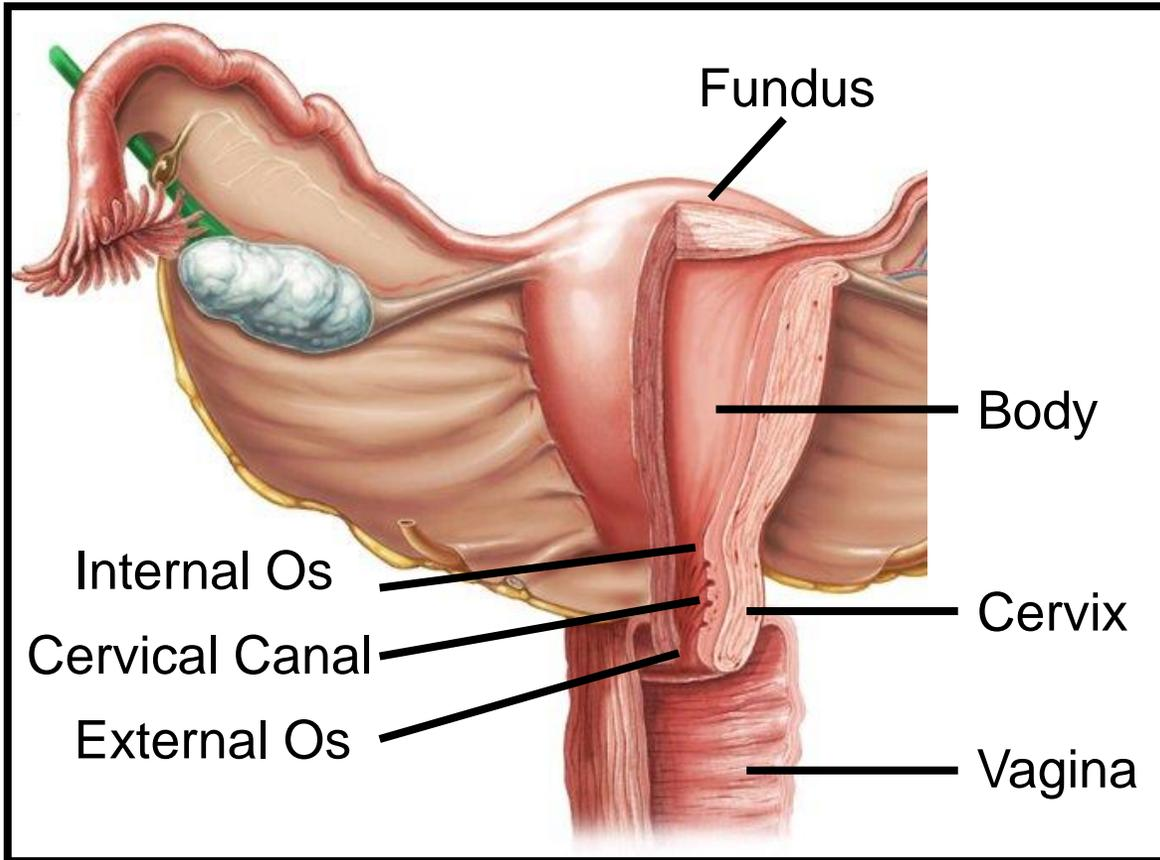

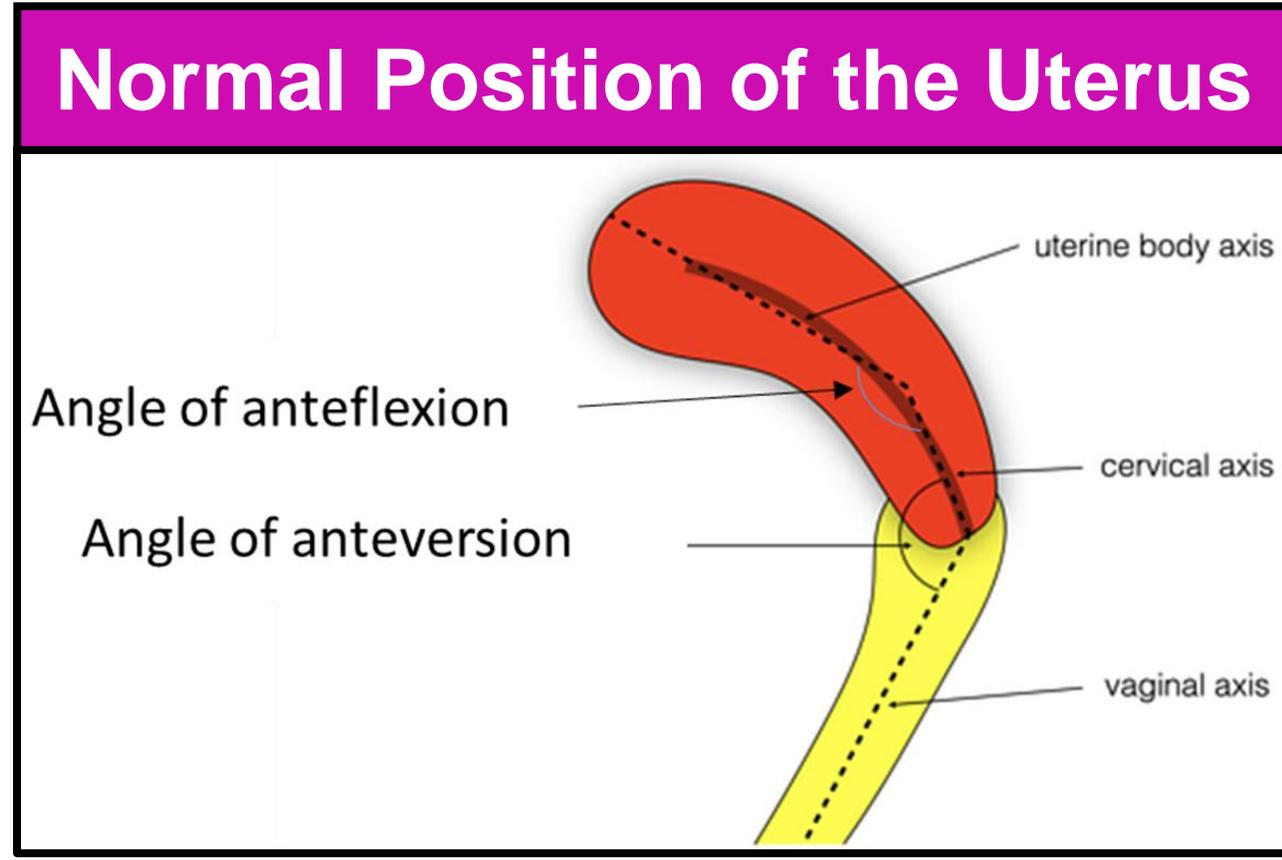

# Uterus: Supporting Ligaments



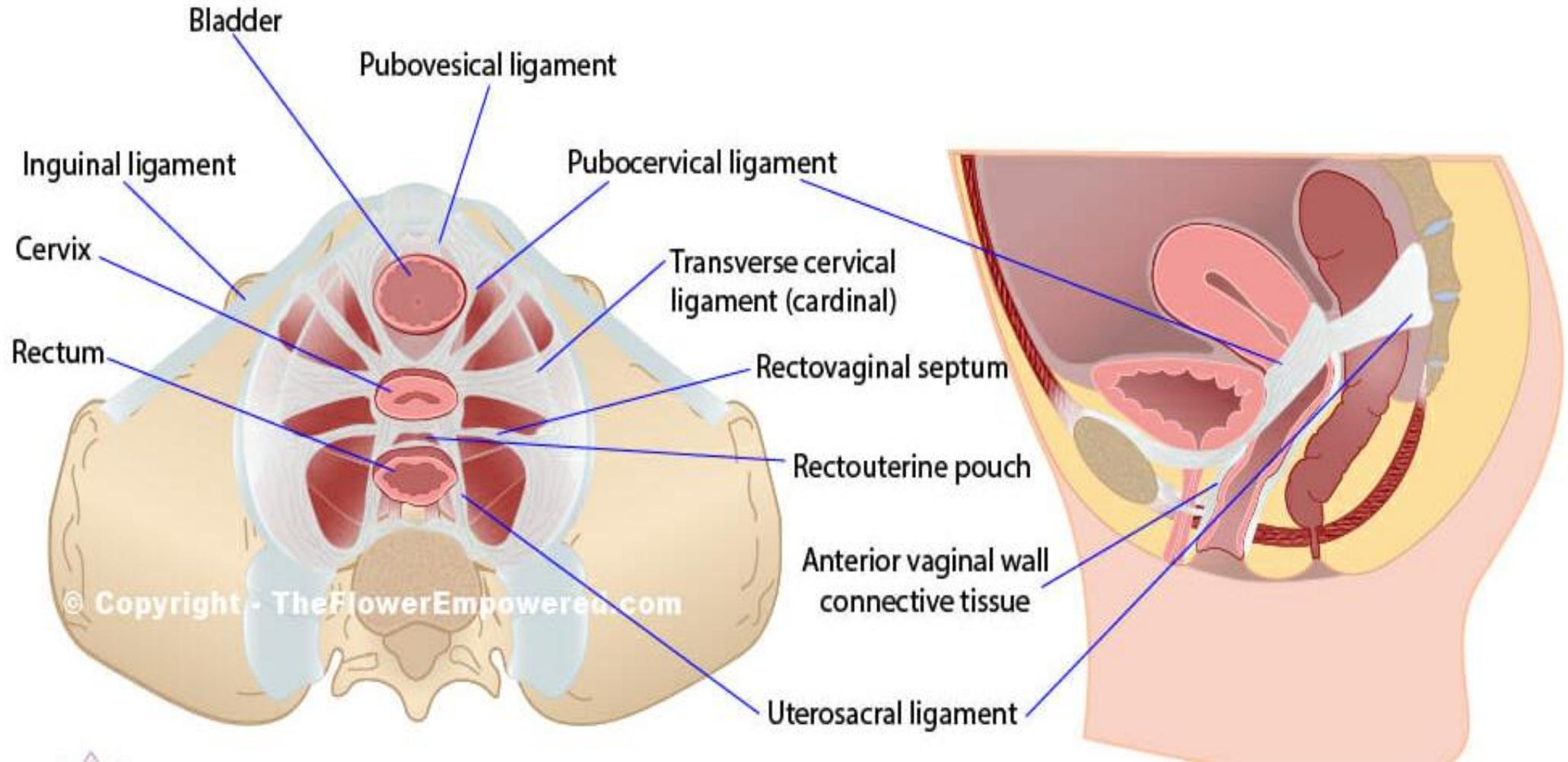

# Vagina



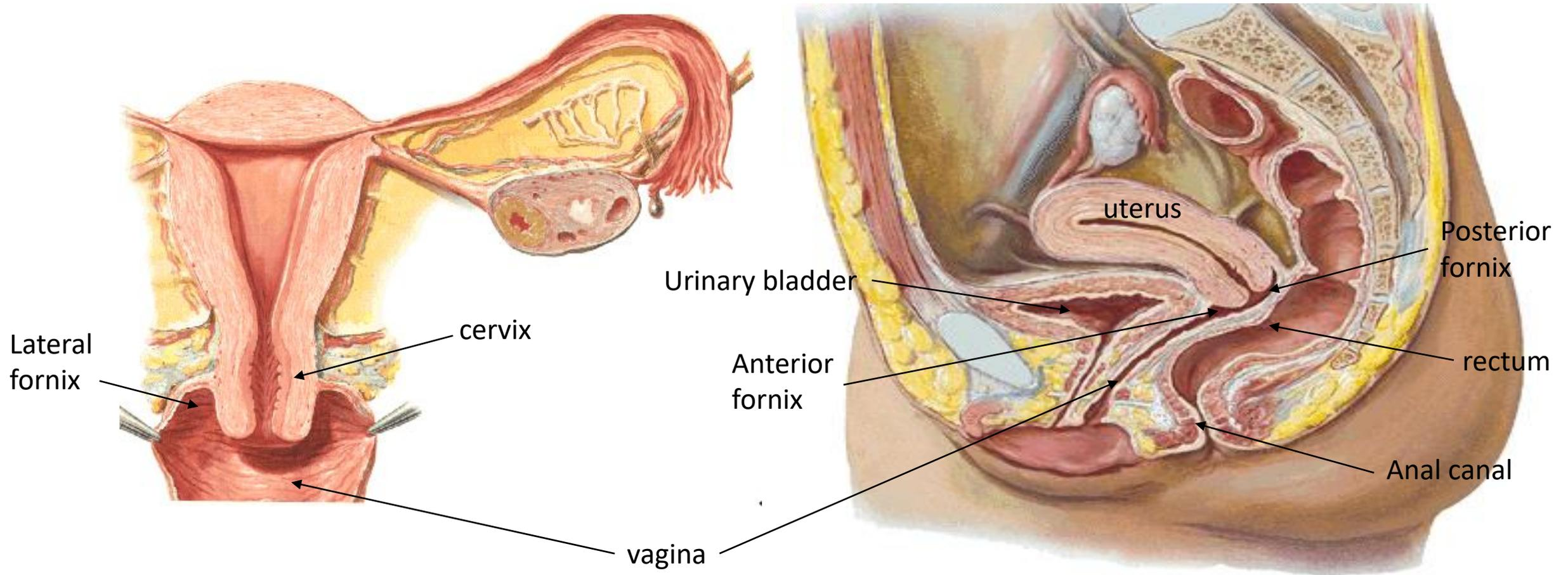

# Arterial Supply



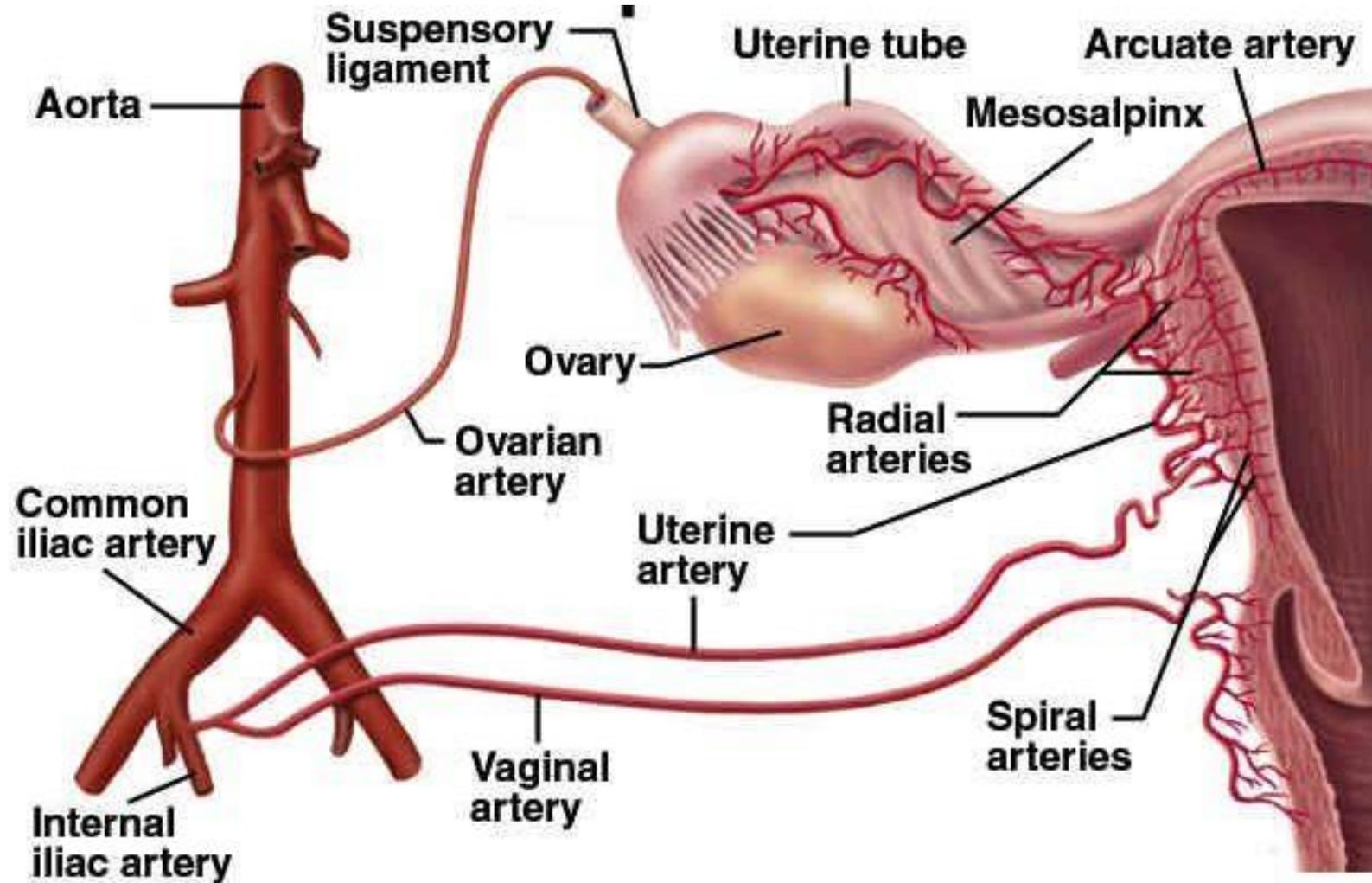

# Venous Drainage



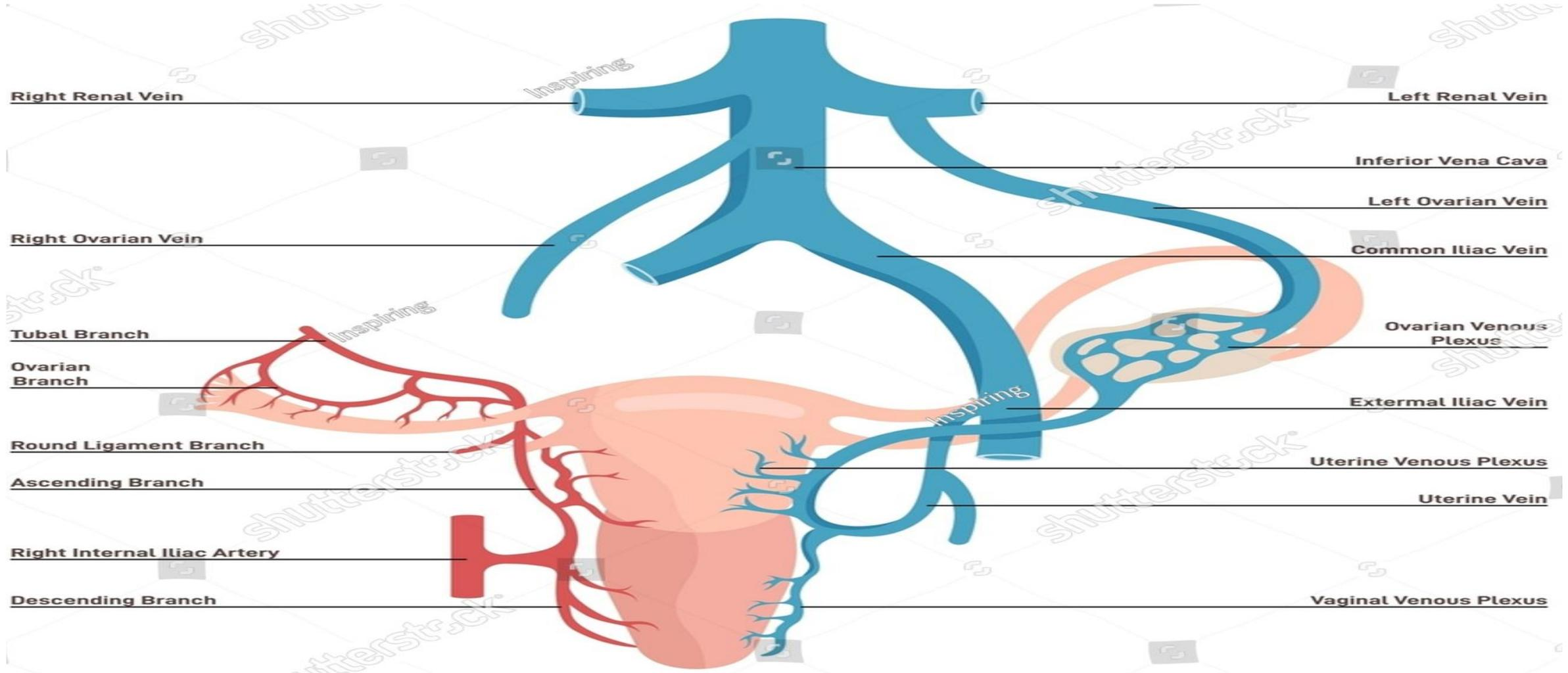

# Lymphatic Drainage



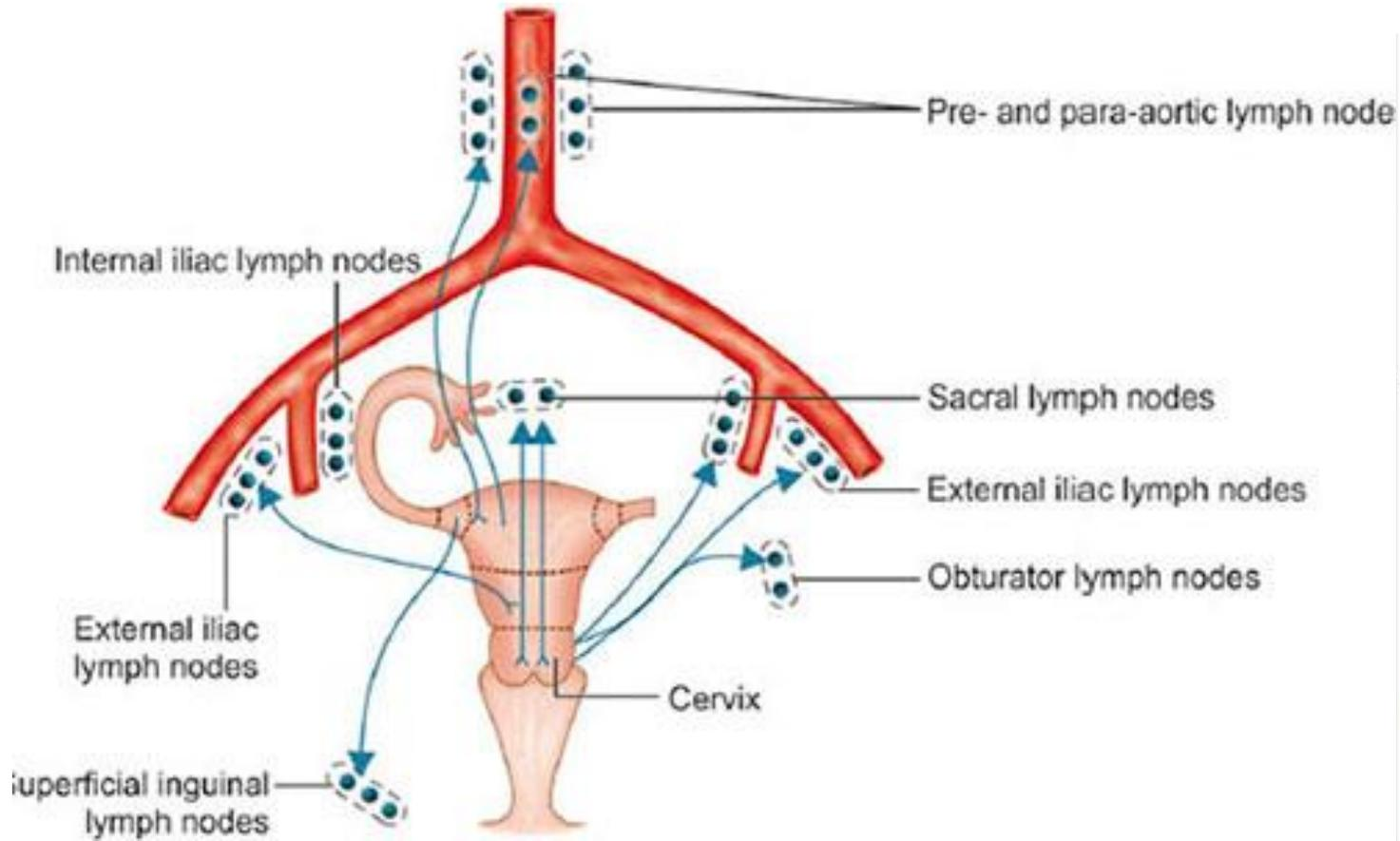

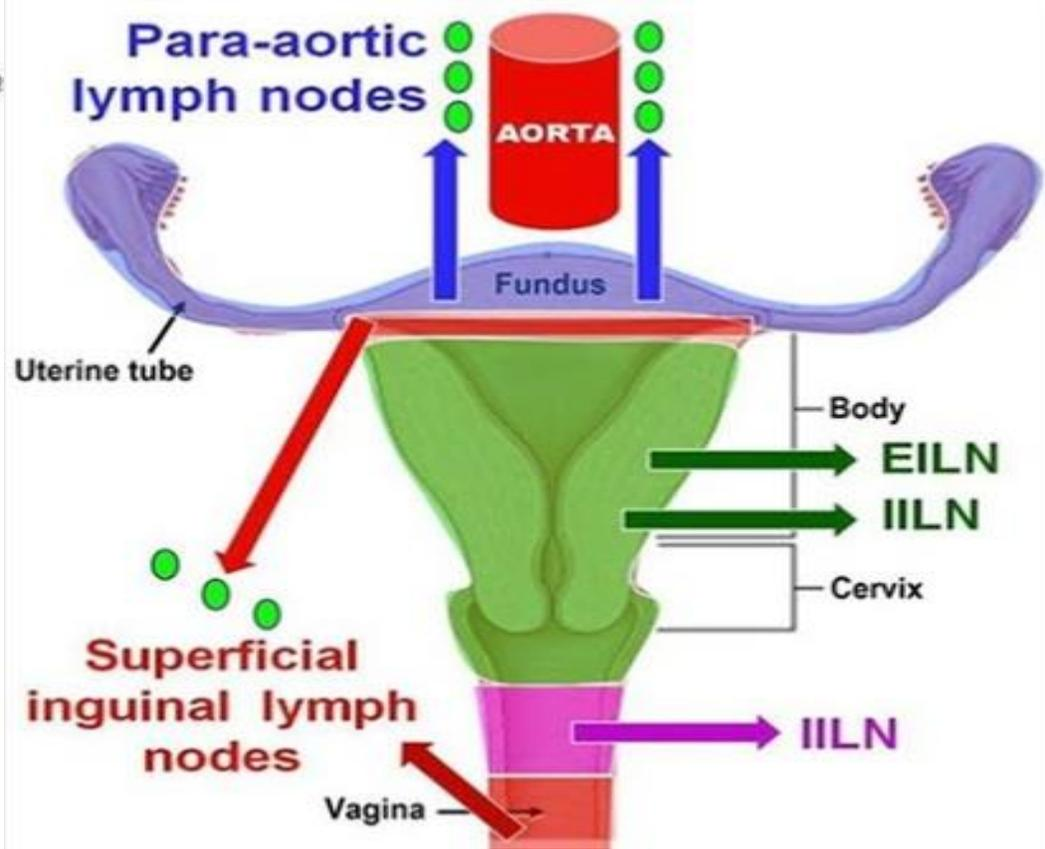

Thank You!