

# ***CBS-401*** ***Slides***

**by: Asma'a ElMawy**

# histology

- 1.pacinian corpuscle
- 2.nerve trunk (osmic acid)
- 3.spinal ganglia
- 4.cornea
- 5.retina

# pacinian corpuscle



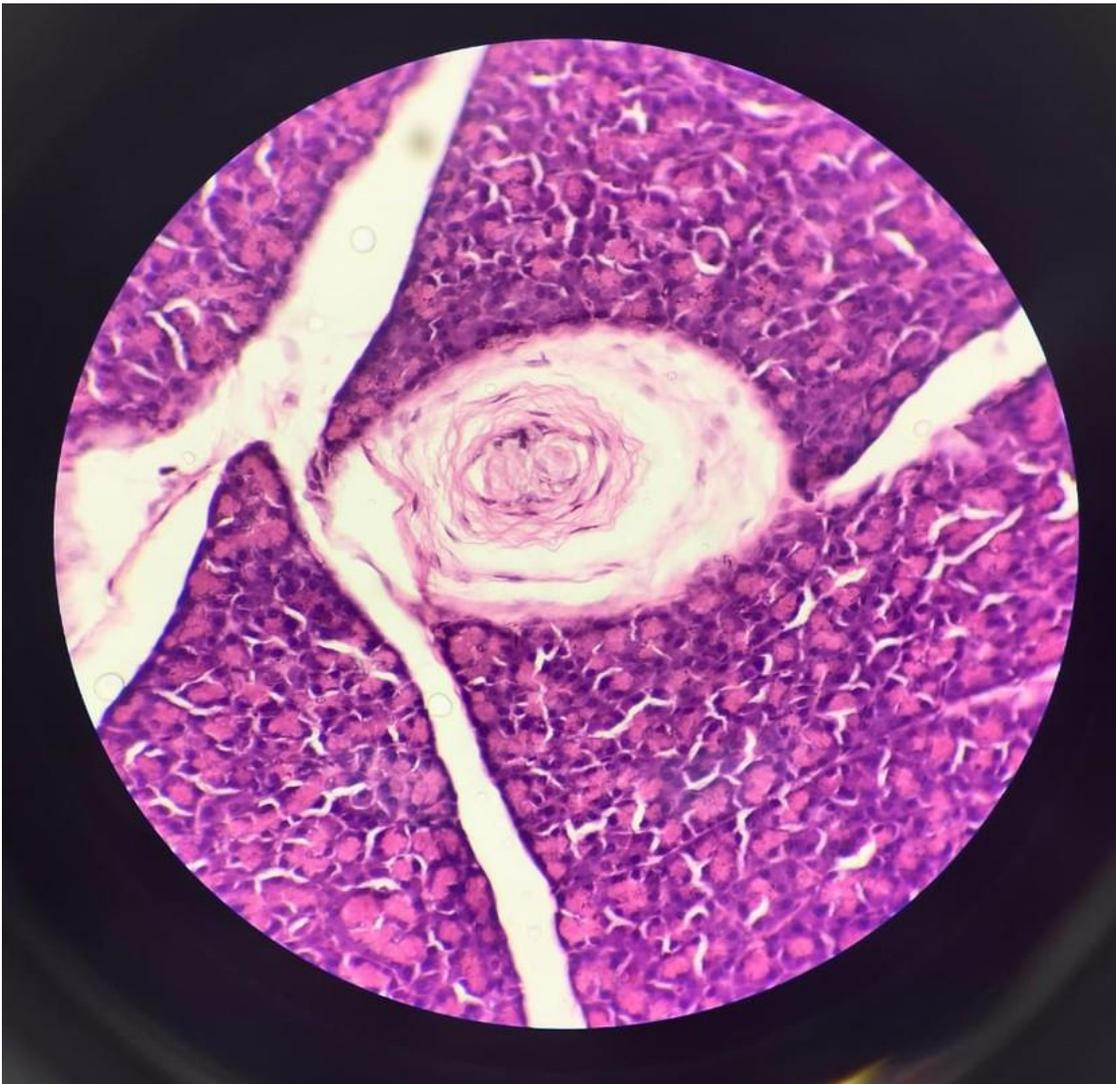

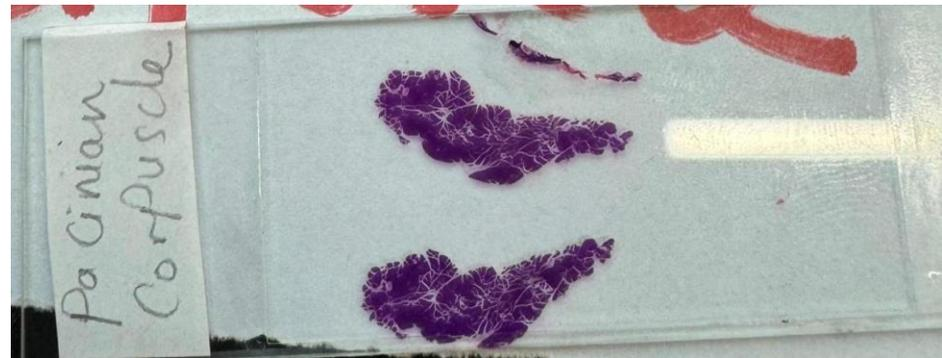

# nerve trunk (osmic acid)



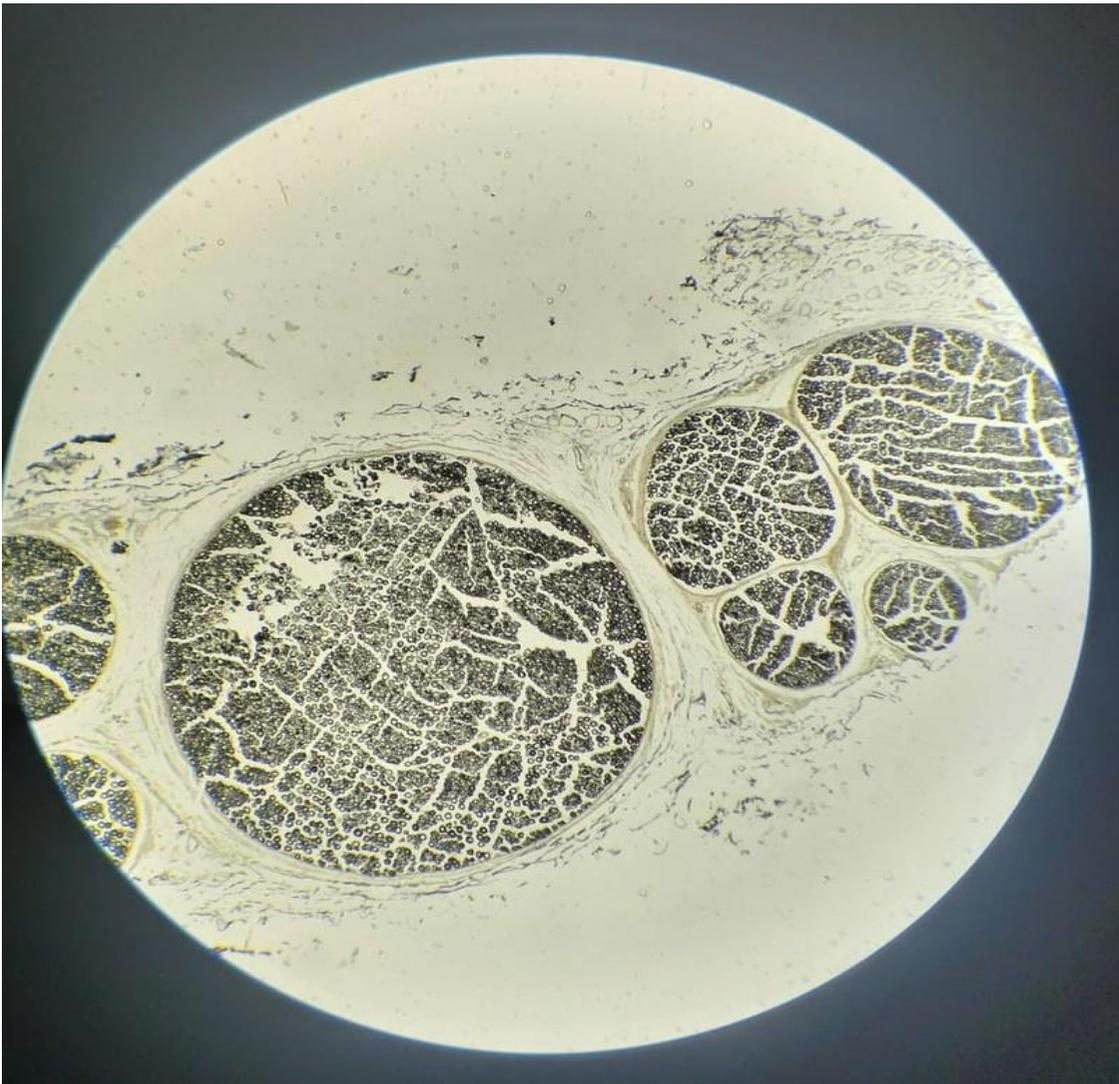

# spinal ganglia



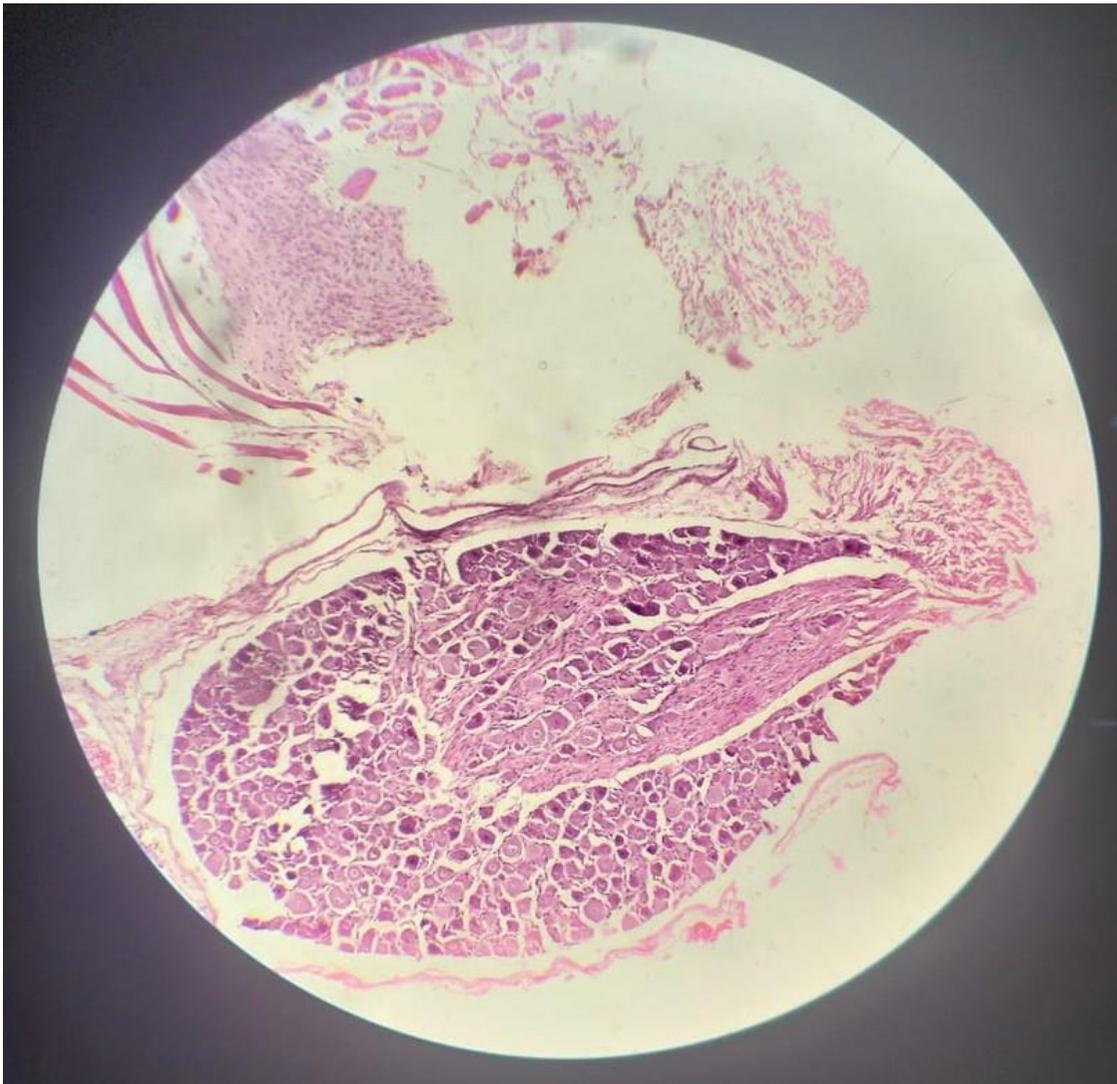

# cornea



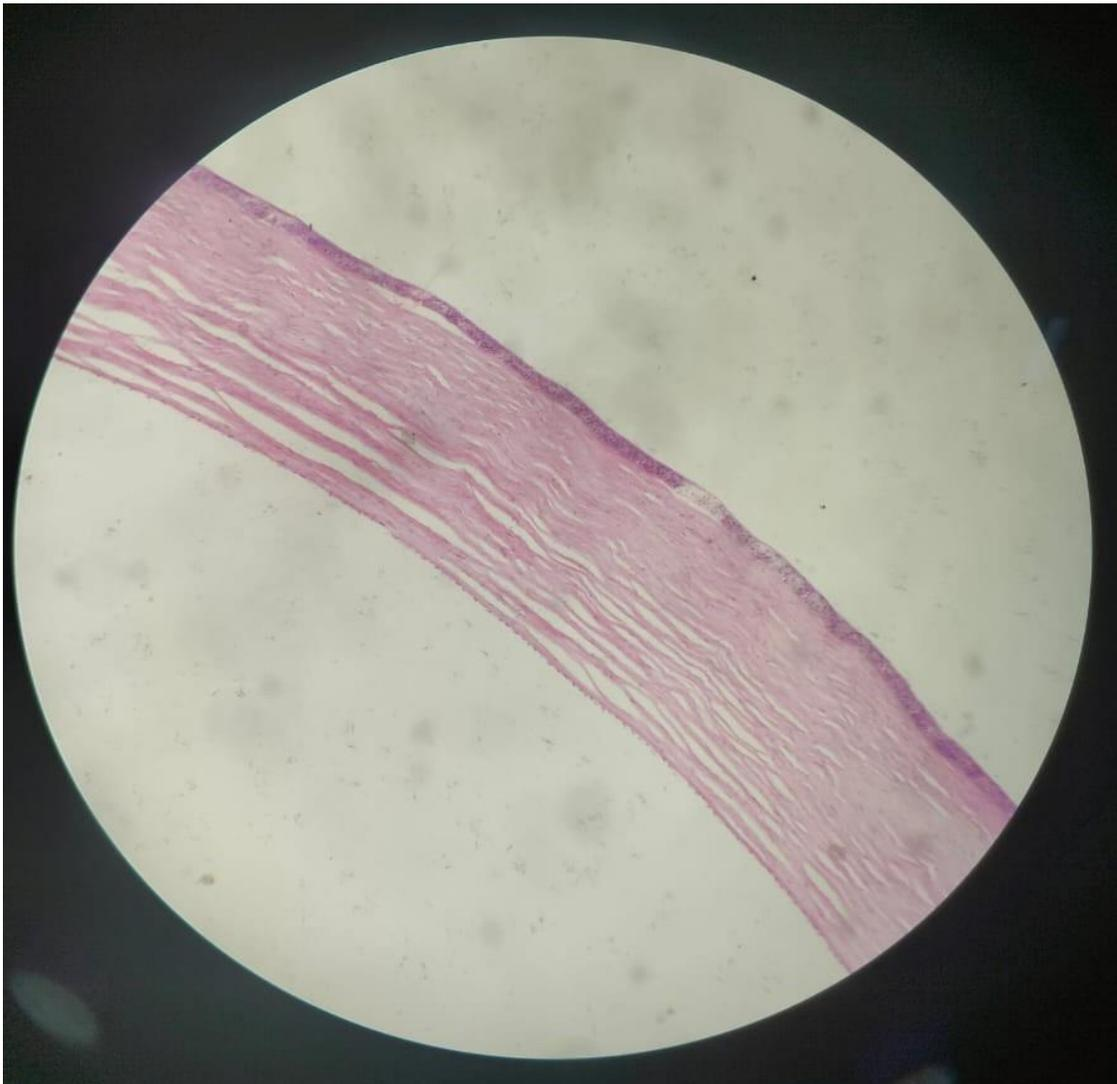

# retina

