# pathology

## Endocrine:

1. multi-nodular goiter (MNG)
2. papillary thyroid carcinoma
3. pituitary adenoma (2 photos)
4. pheochromocytoma (2 photos)

# multi-nodular goiter



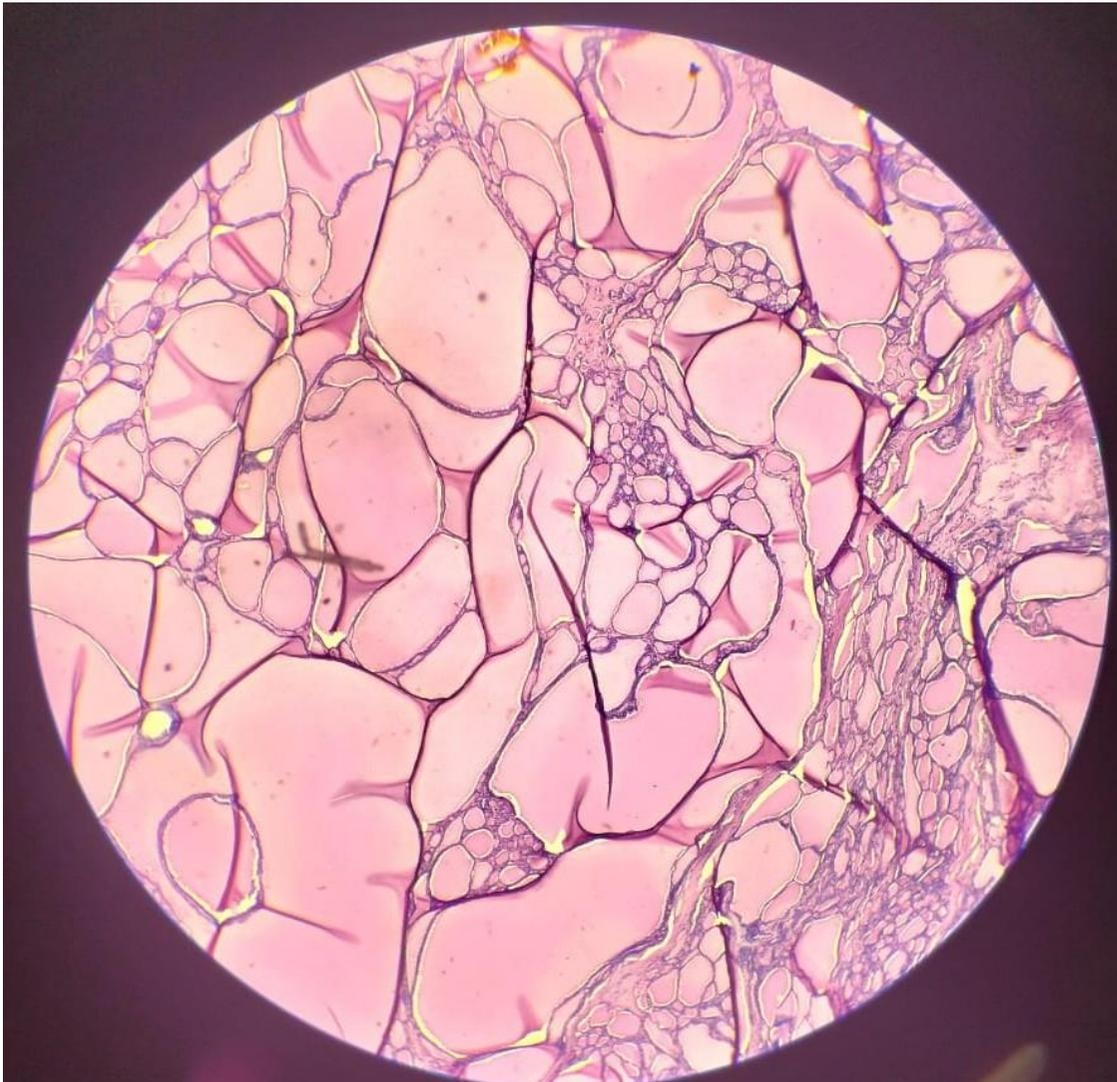

# **papillary thyroid carcinoma**



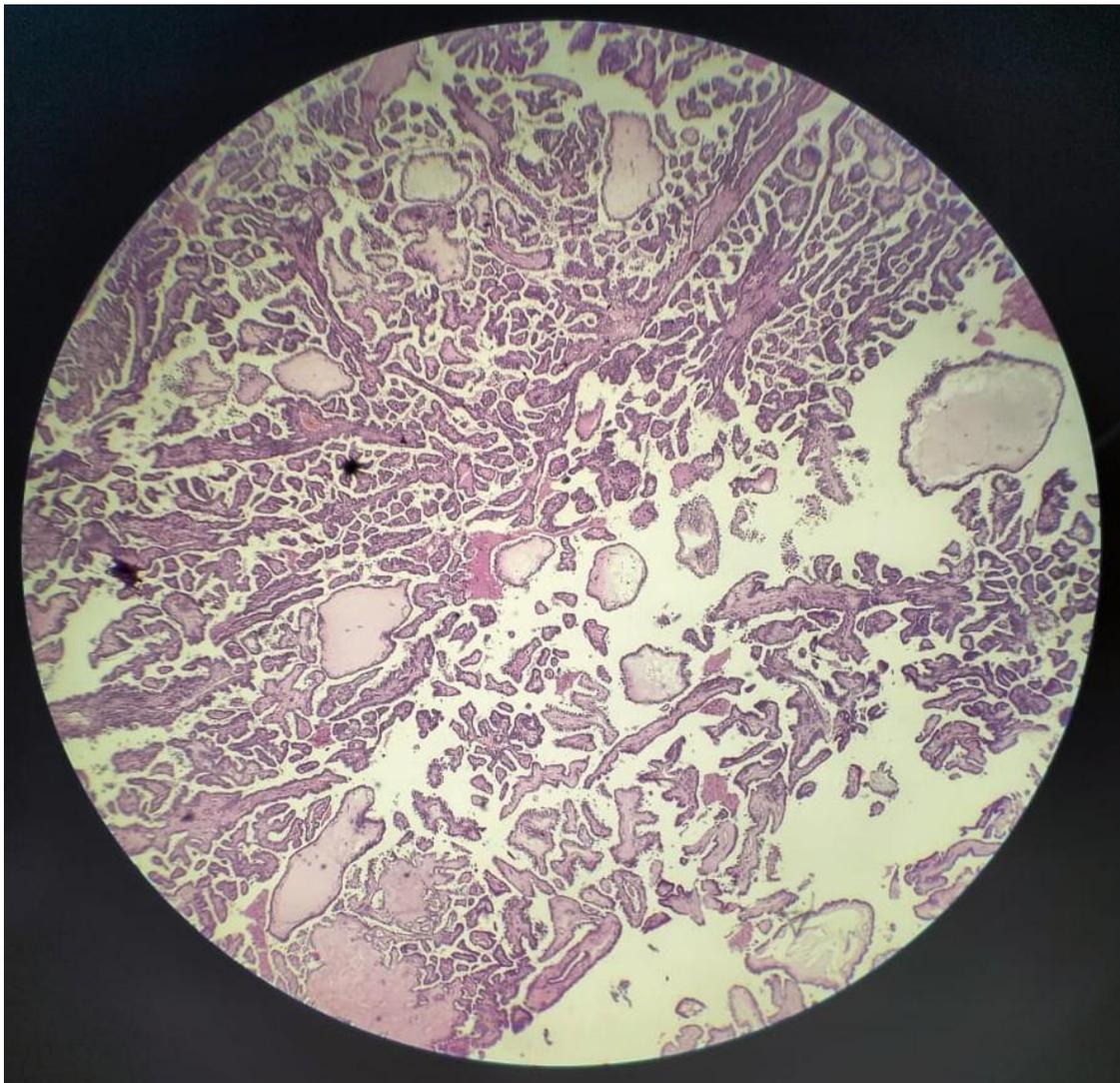

# pituitary adenoma



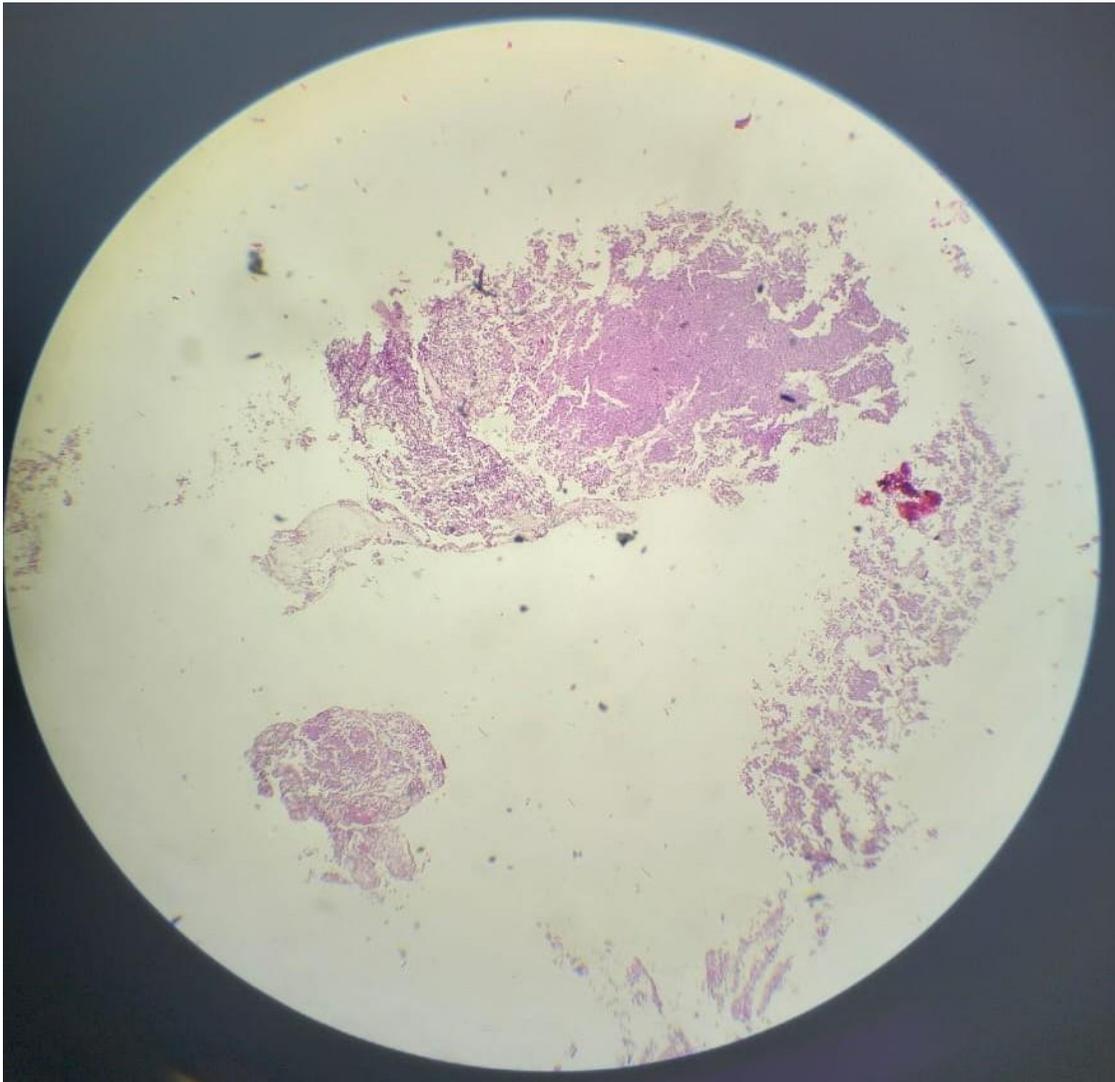

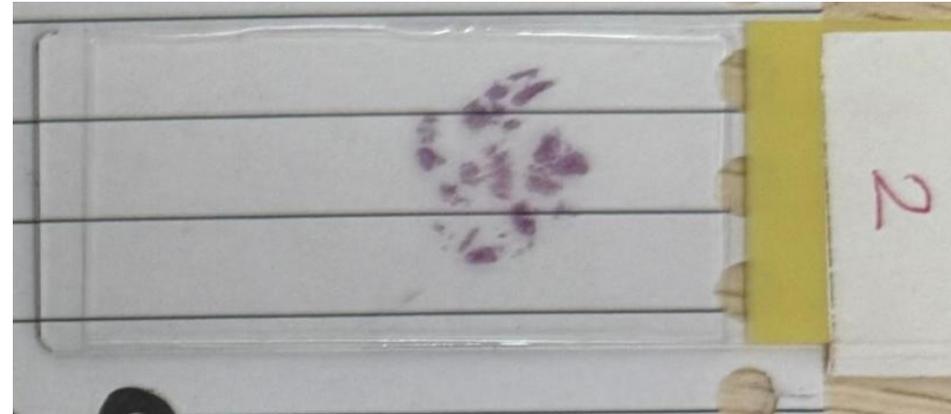

# pituitary adenoma



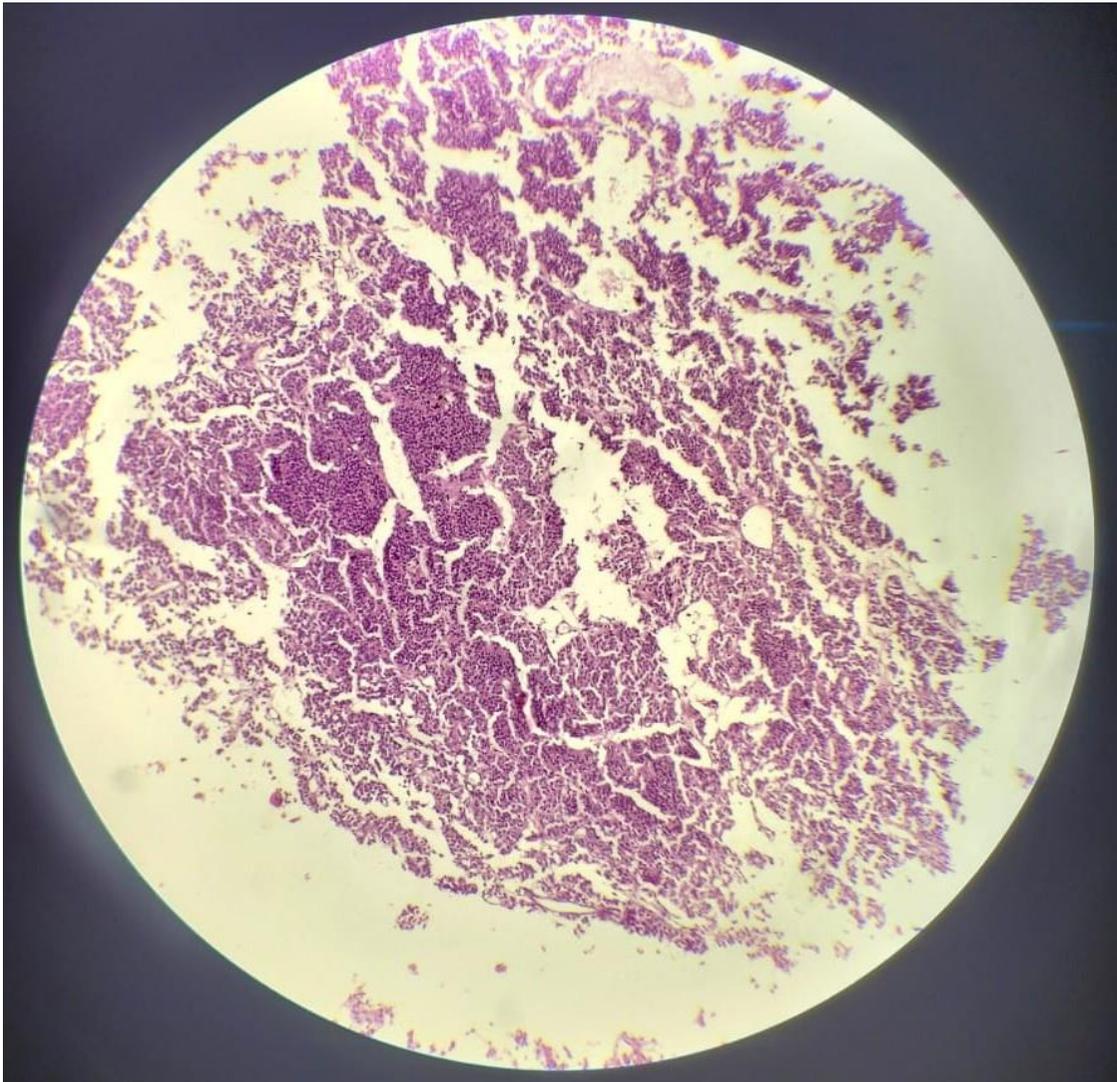

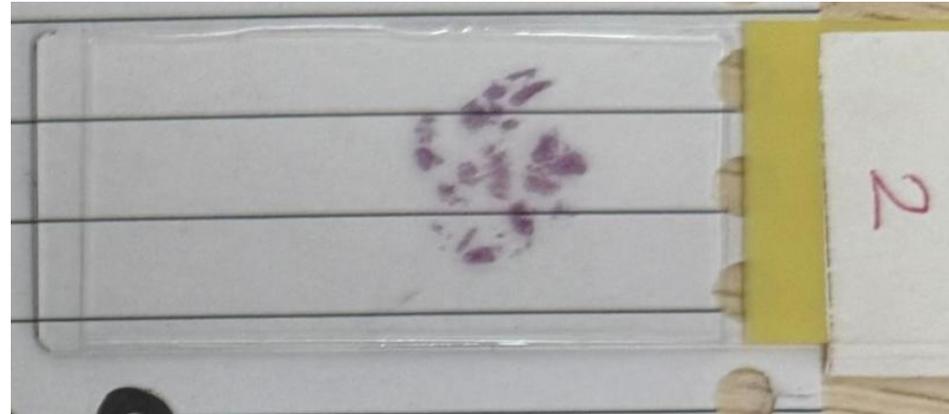

# pheochromocytoma



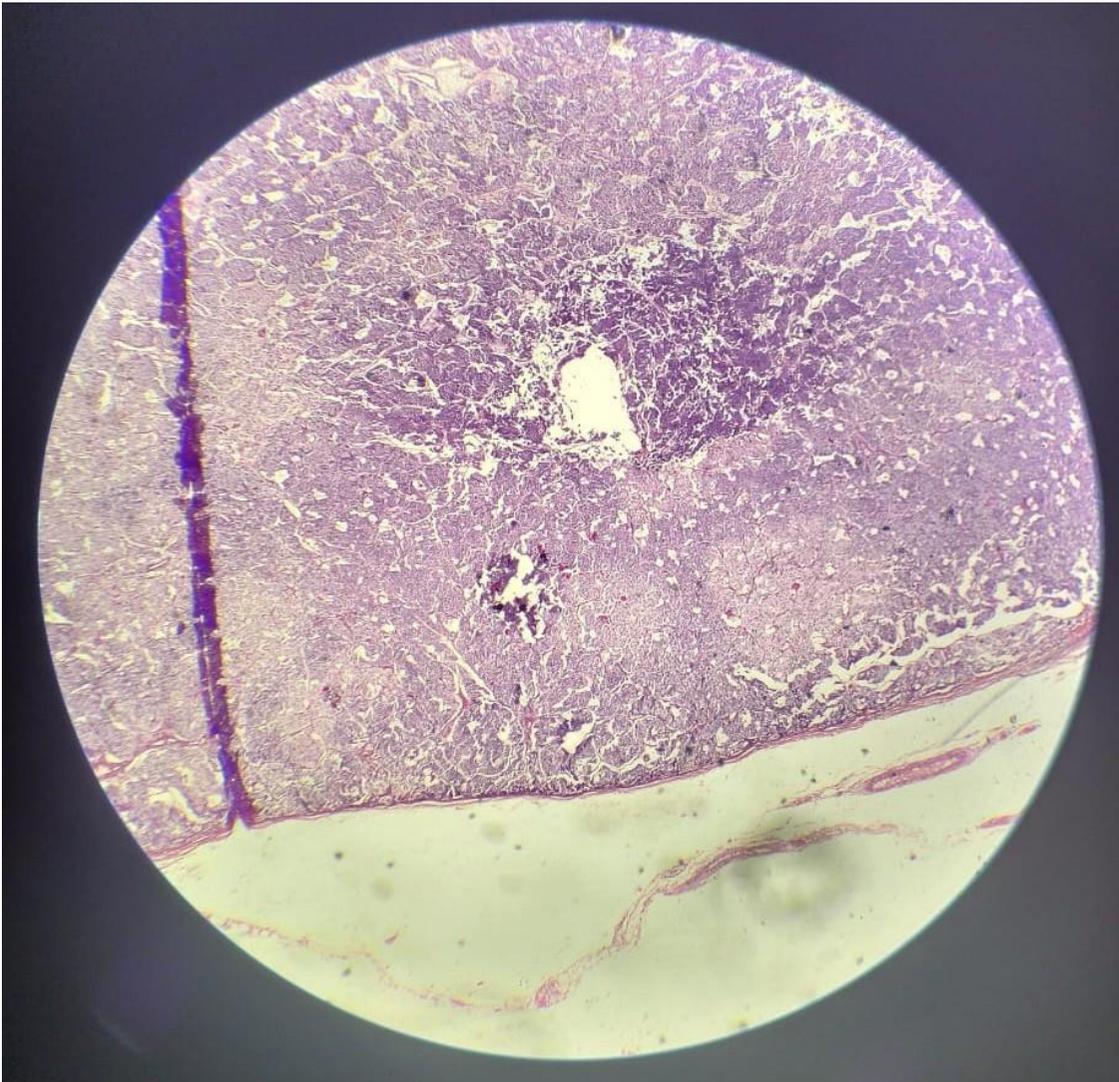

# pheochromocytoma



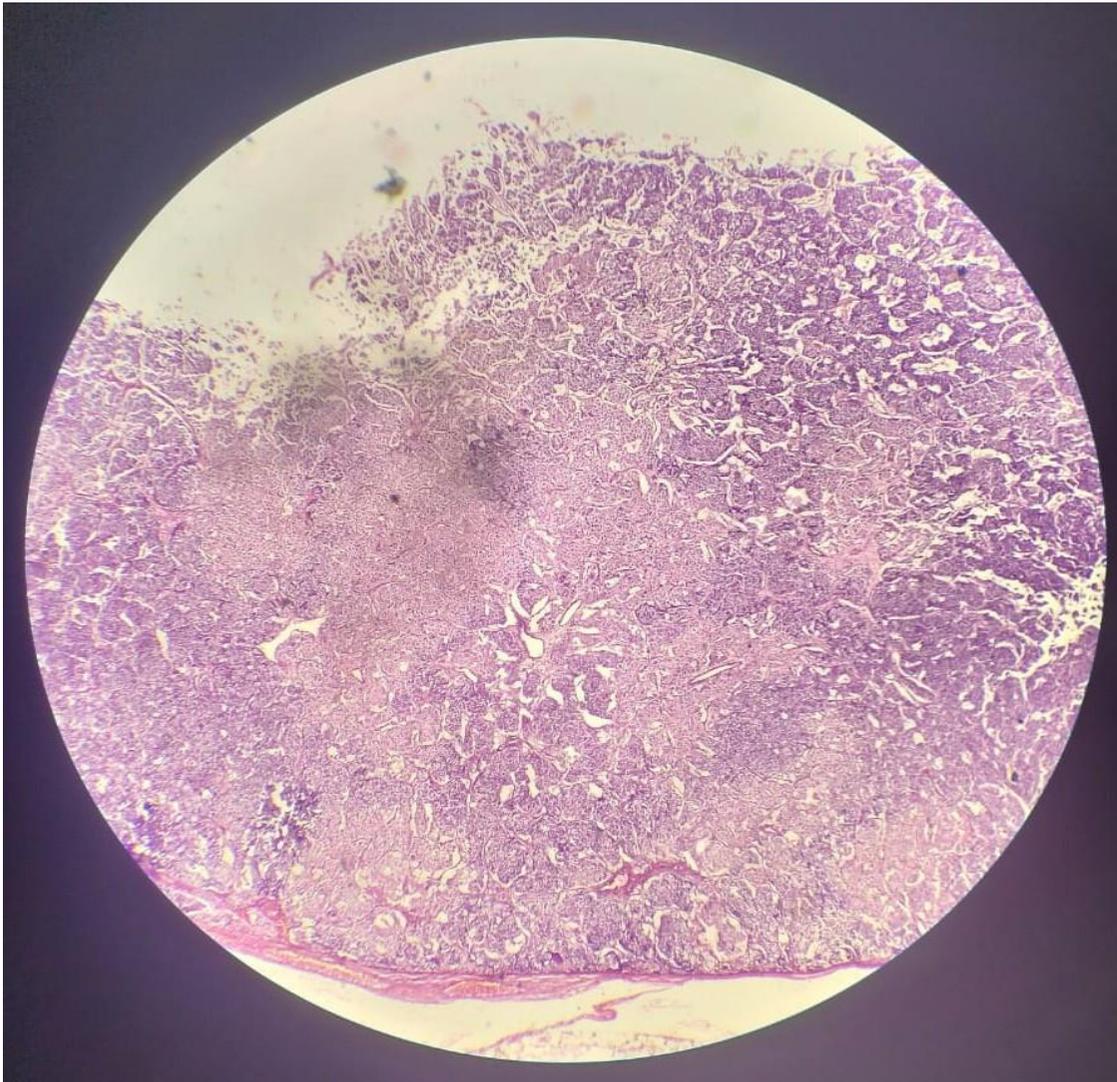

# pathology

Reproductive: (female)

1. adenomyosis
2. fibroadenoma
3. leiomyoma (2 photos)
4. invasive breast carcinoma (2 photos)

Reproductive: (male)

1. seminoma
2. benign prostatic hyperplasia

# adenomyosis



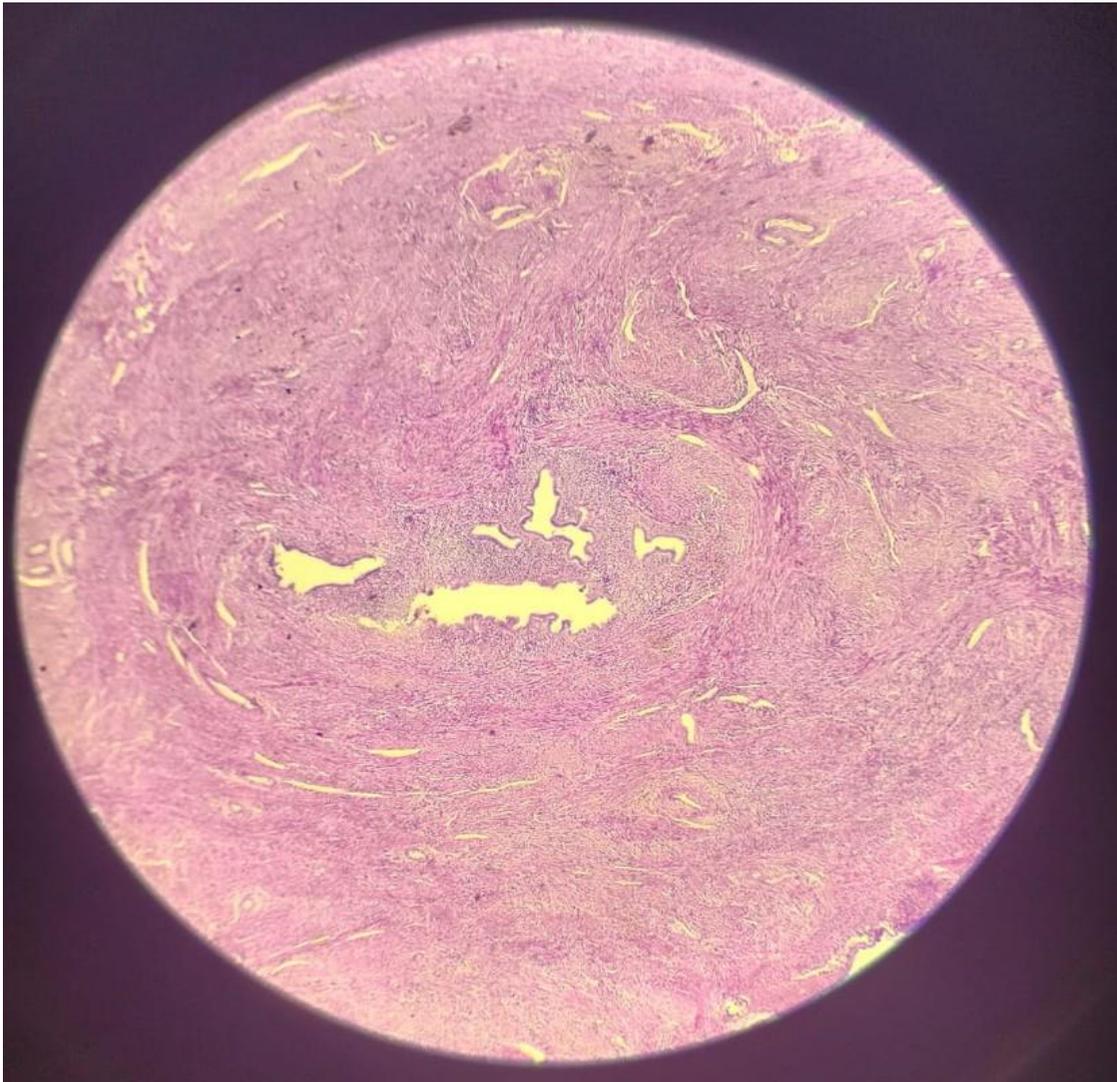

# fibroadenoma



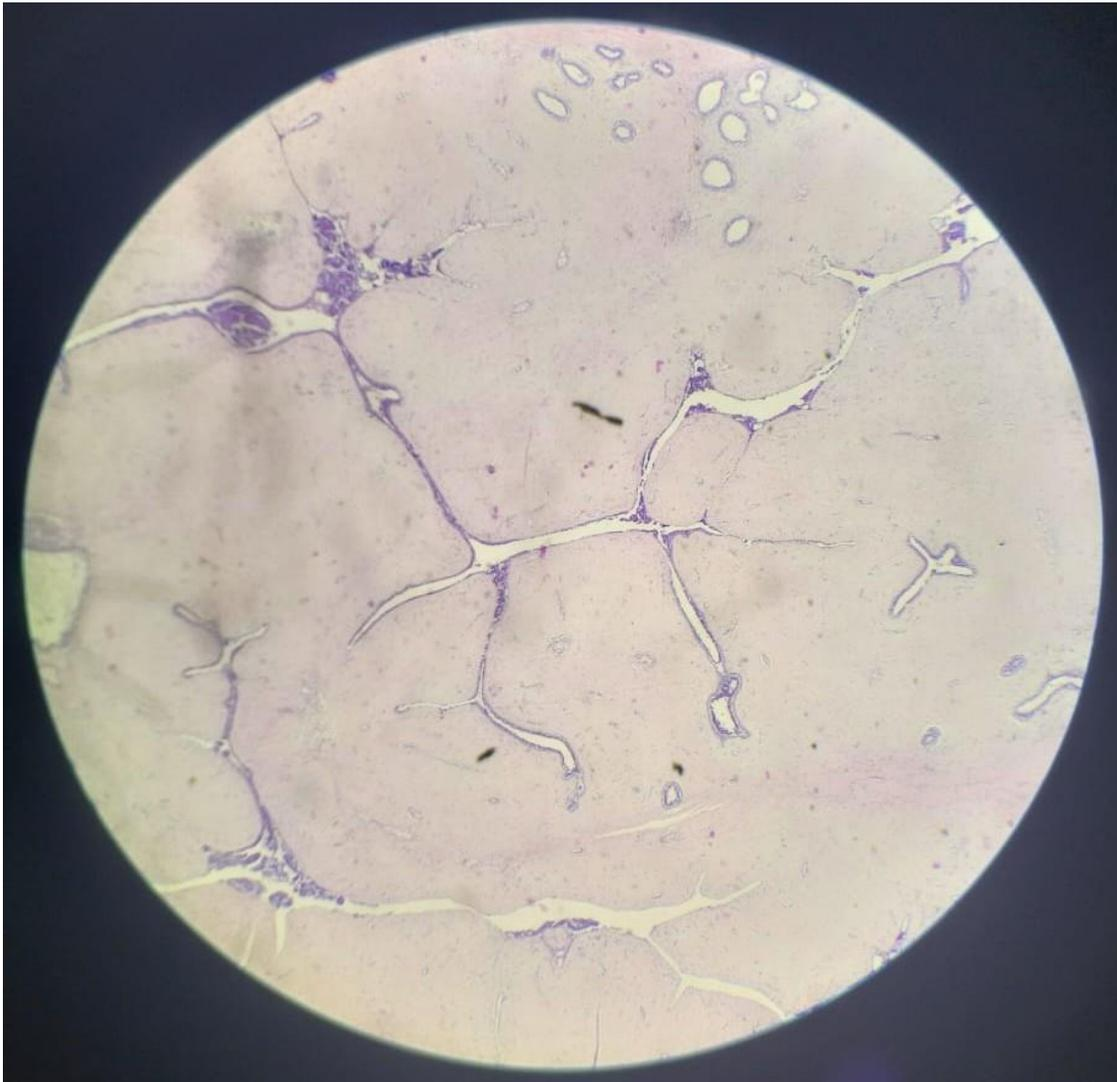

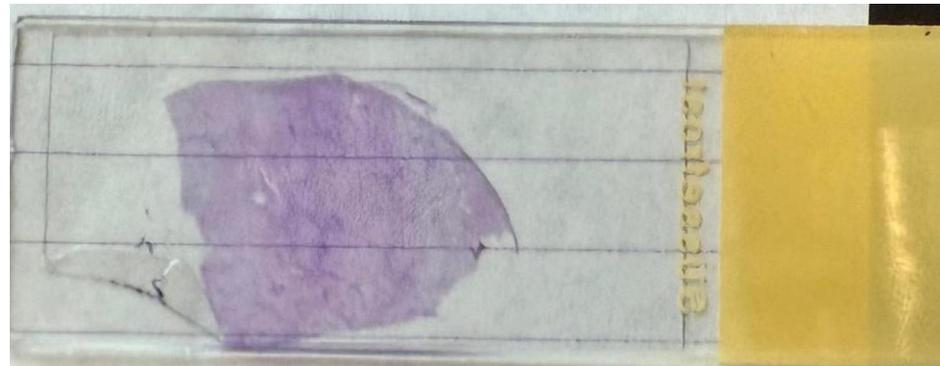

# leiomyoma



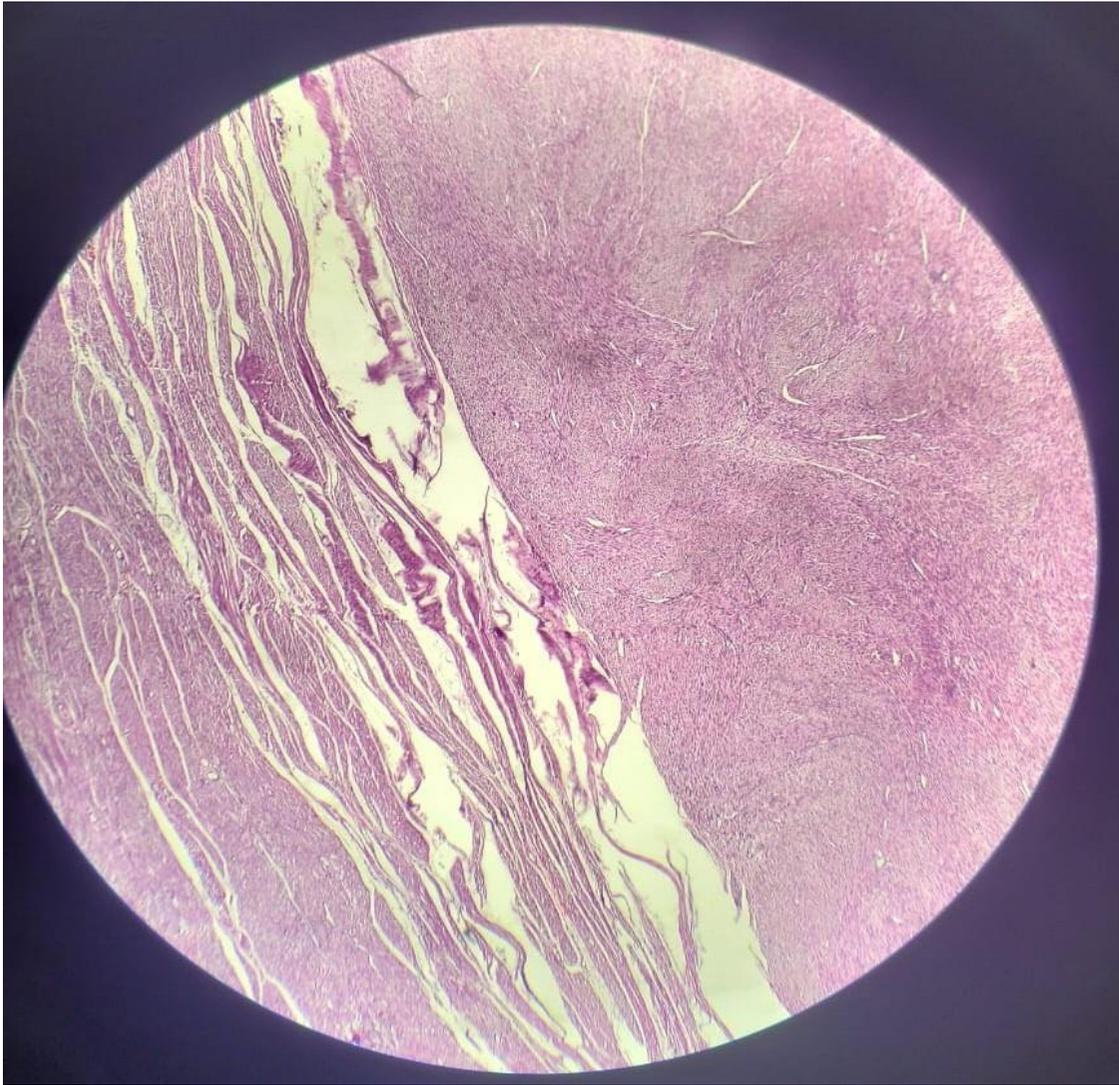

# leiomyoma



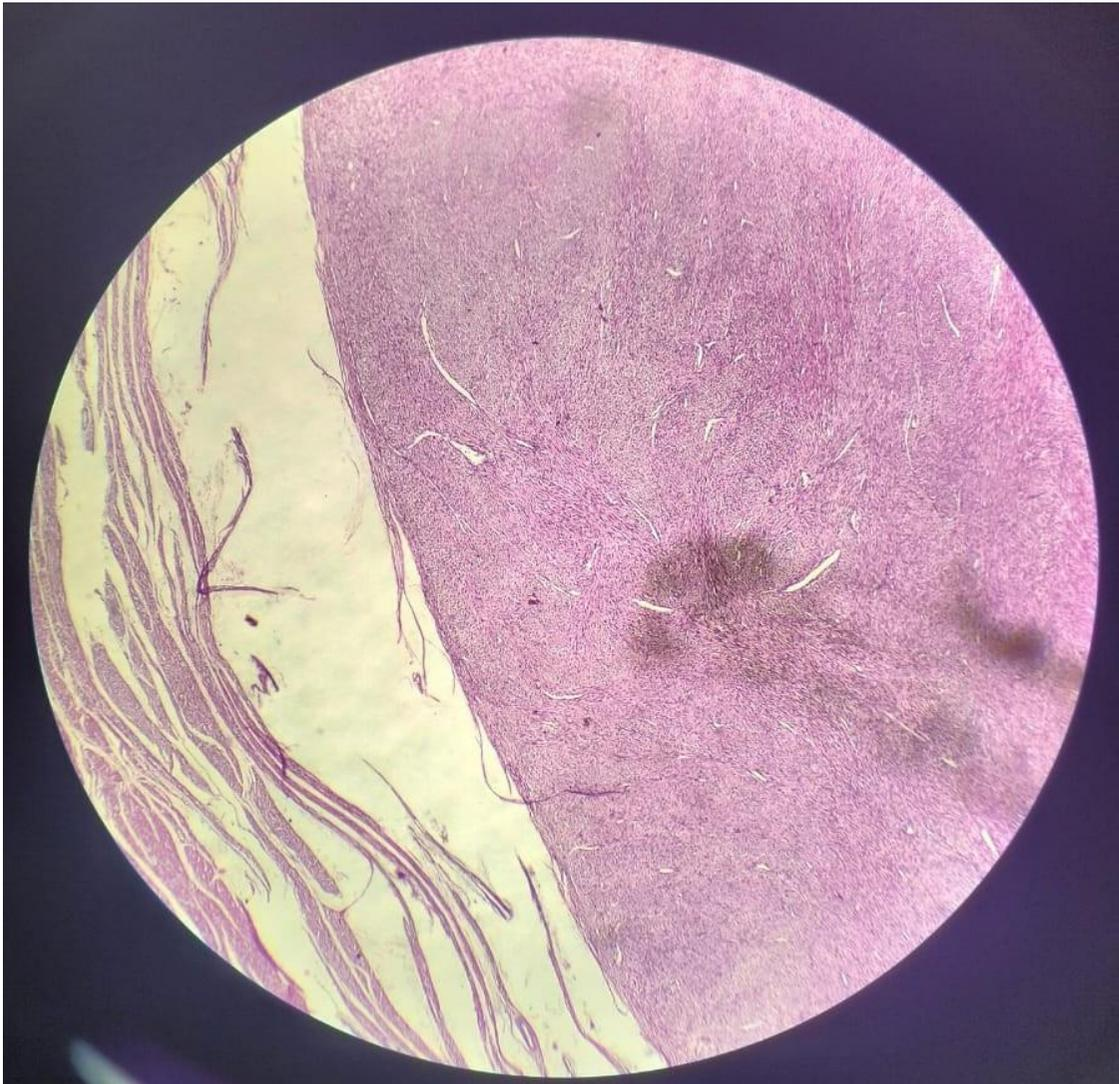

# invasive breast carcinoma



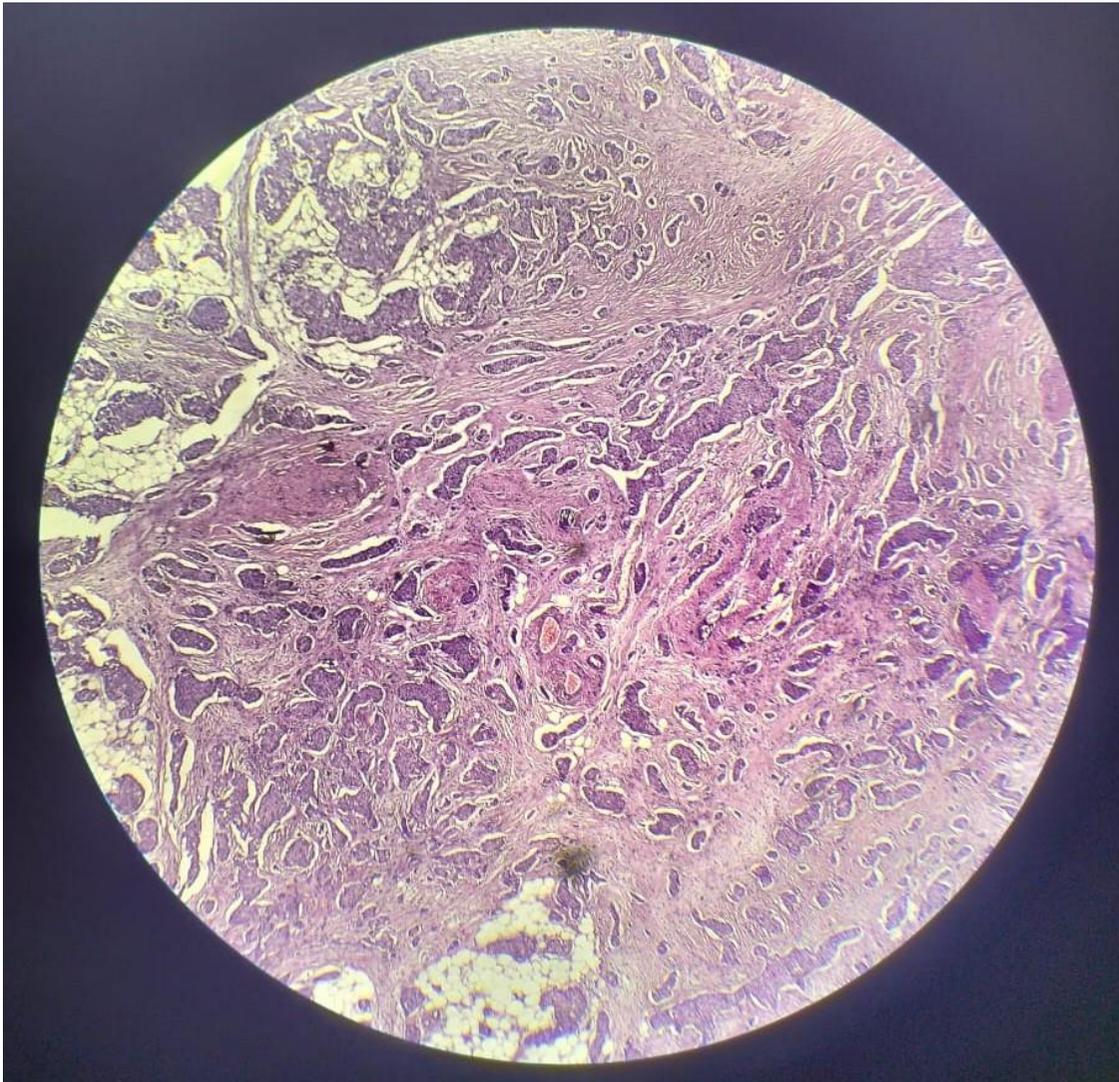

# invasive breast carcinoma



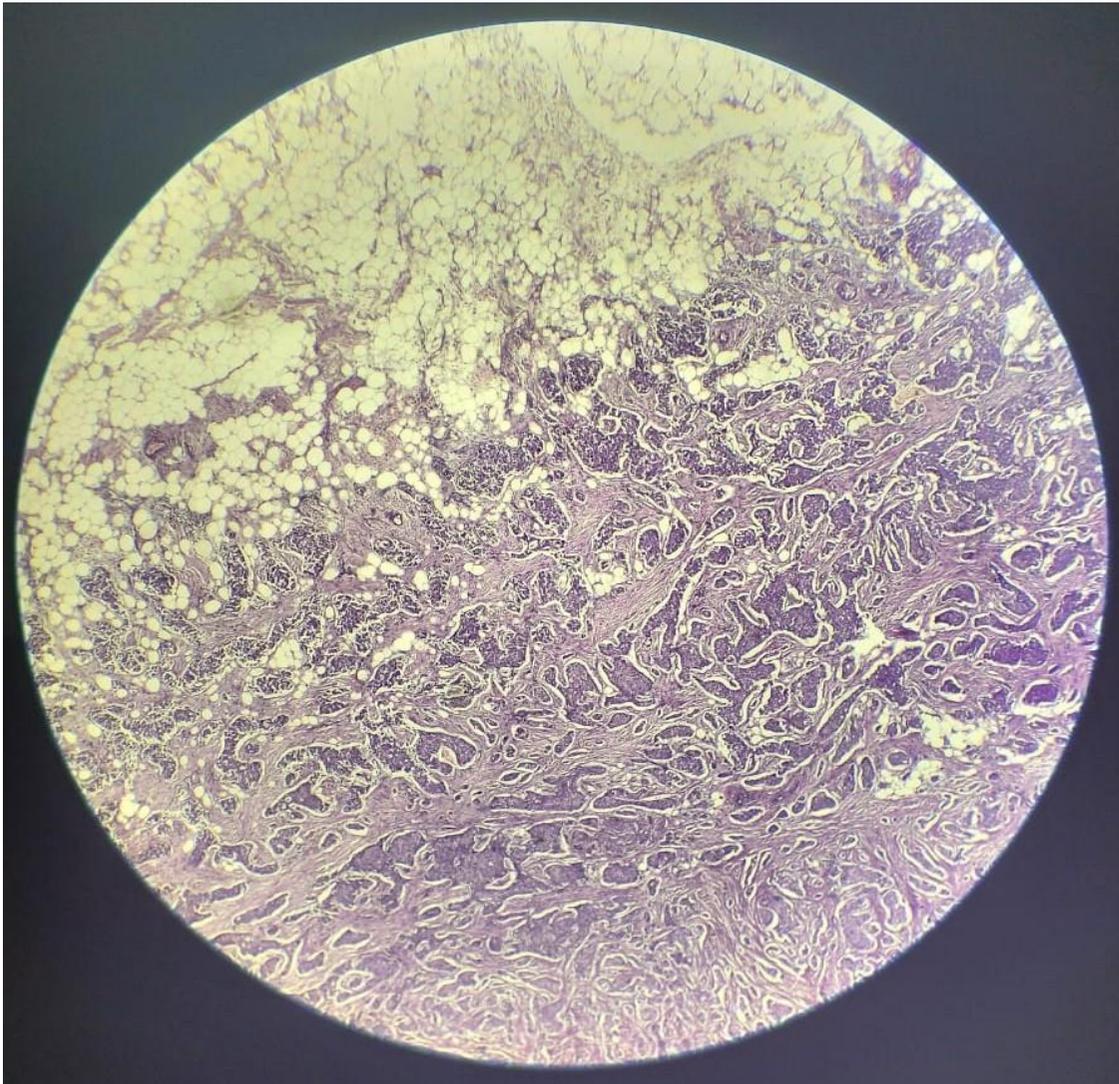

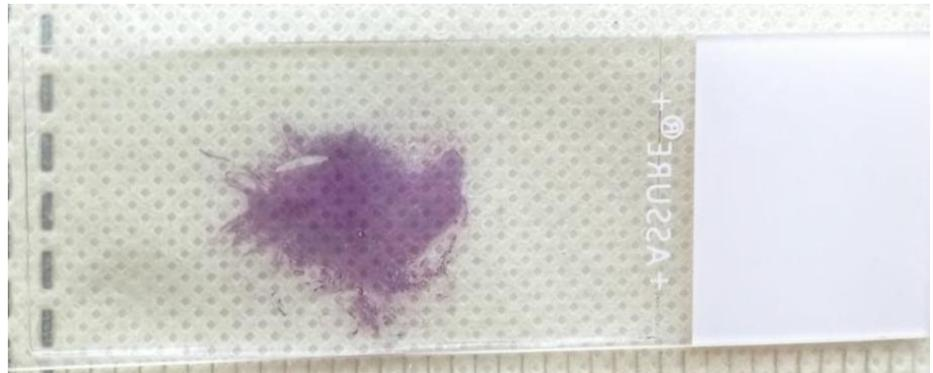

# seminoma



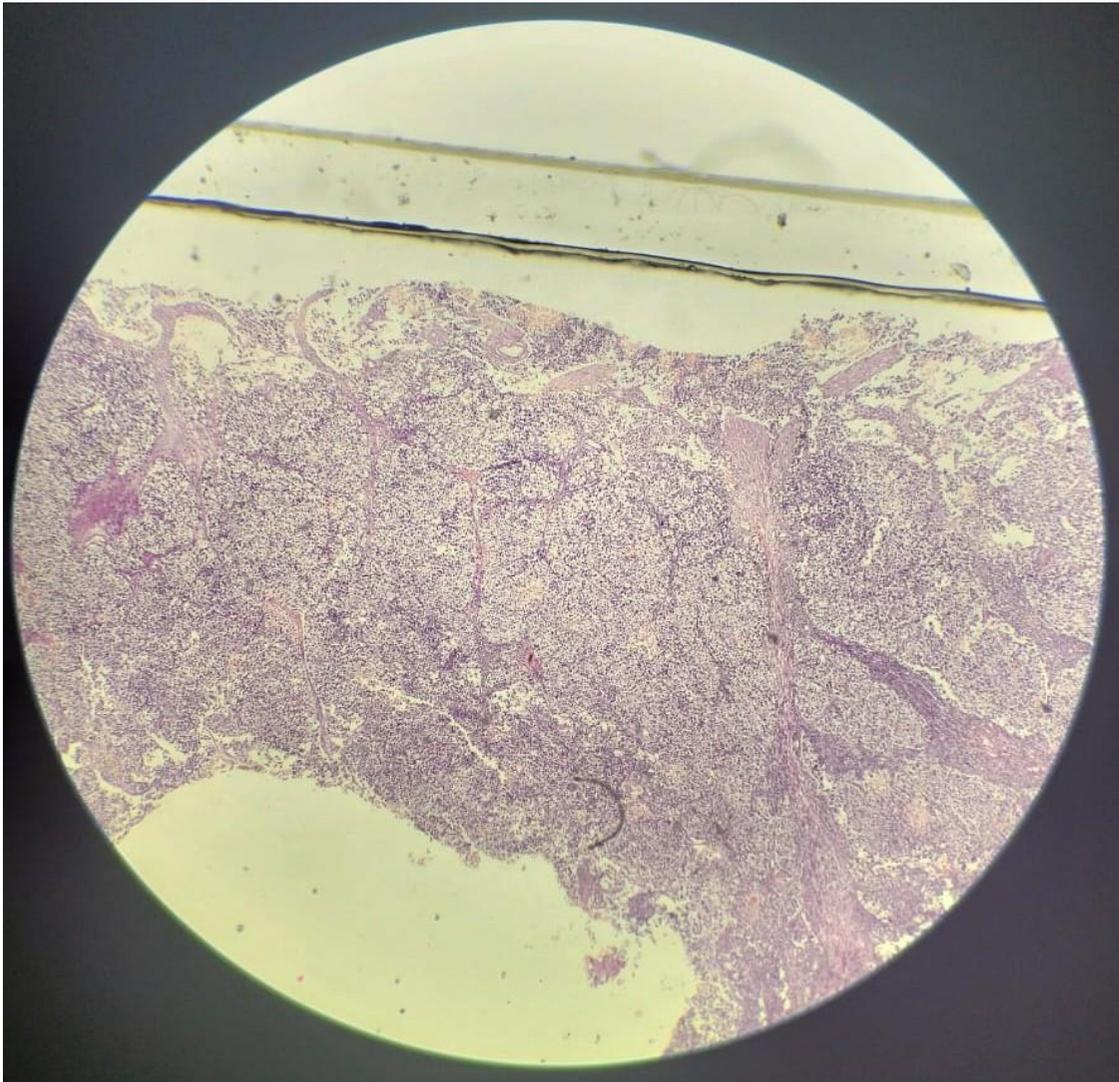

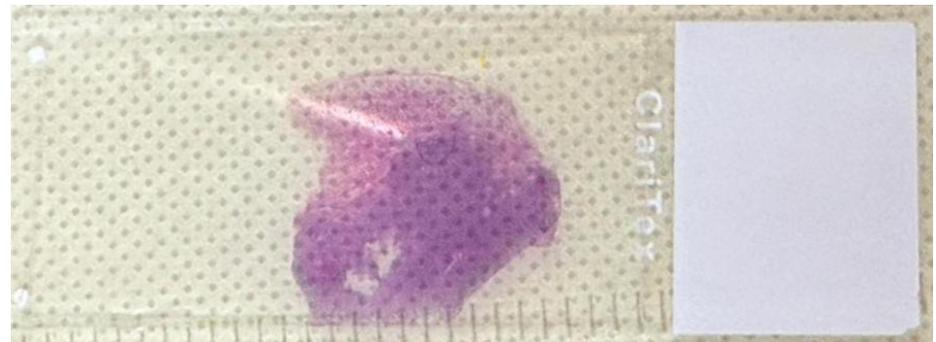

# benign prostatic hyperplasia



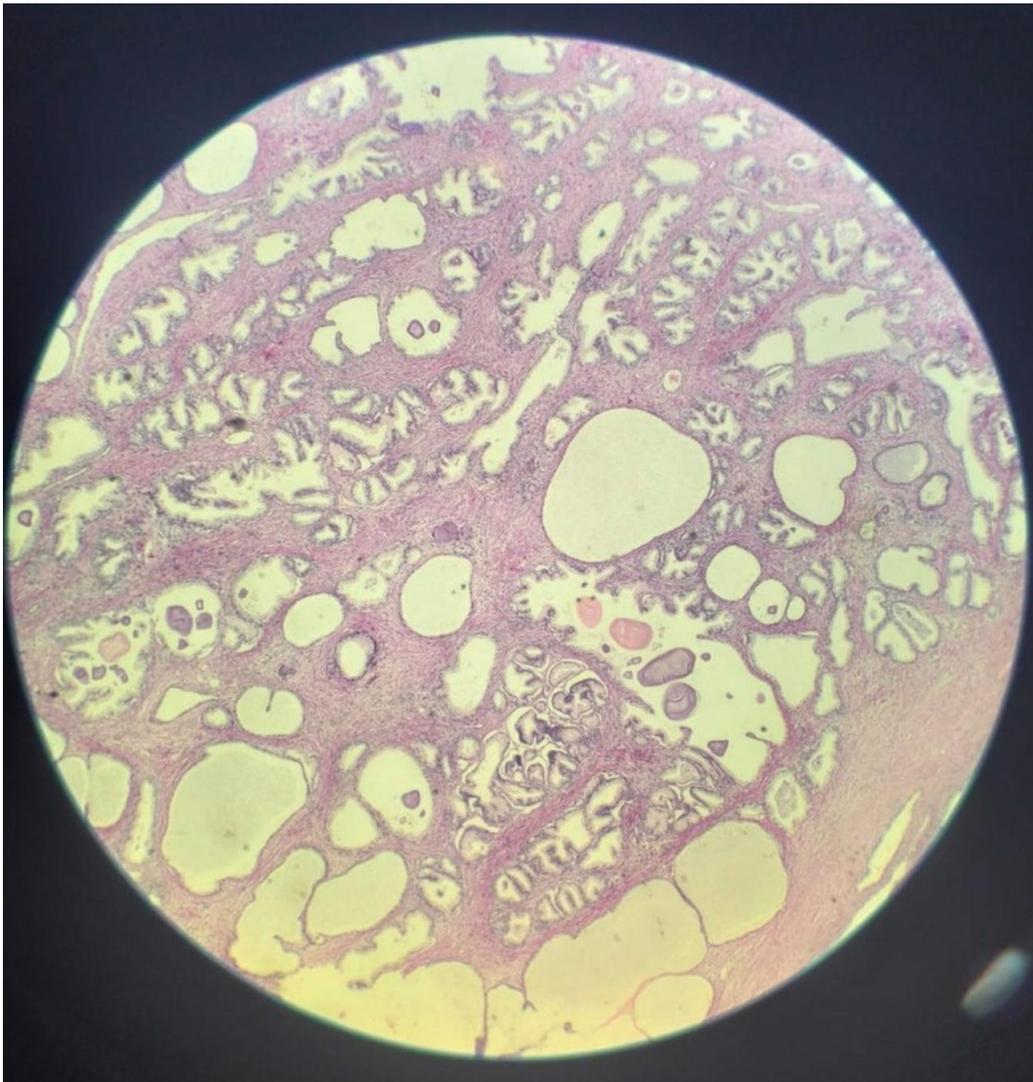

بالتوفيق و السداد  
بإذن الله تعالى  
لا تنسوننا من دعائكم