

ENR-402
Slides

by: Asma'a ElMawy

histology

Endocrine:

1. thyroid and parathyroid glands
2. islets of langerhans

Reproductive:

1. ovary
2. fallopian tube
3. uterus
4. testis and epididymis
5. spermatic cord
6. prostate gland

thyroid and parathyroid glands



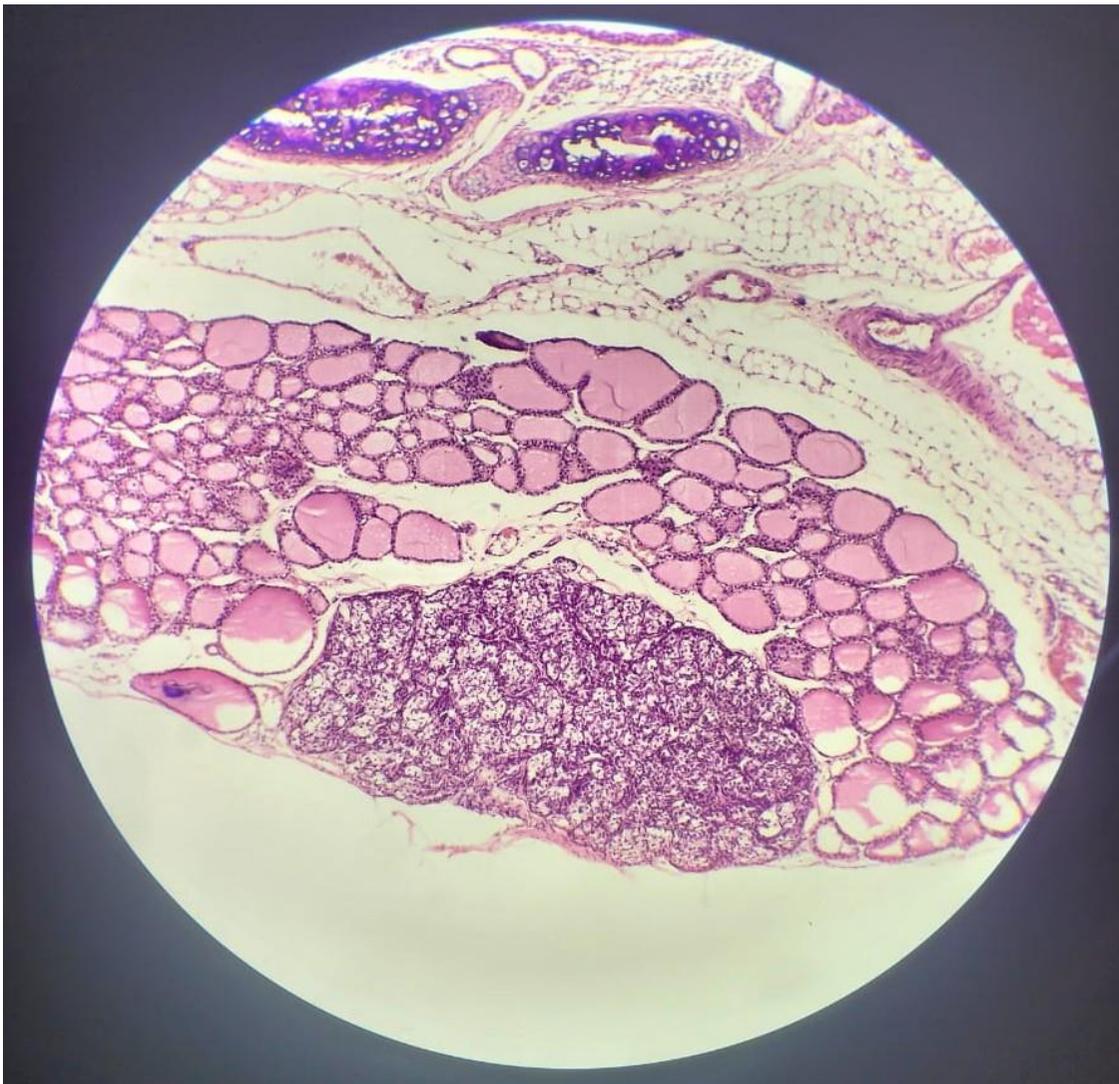

islets of langerhans



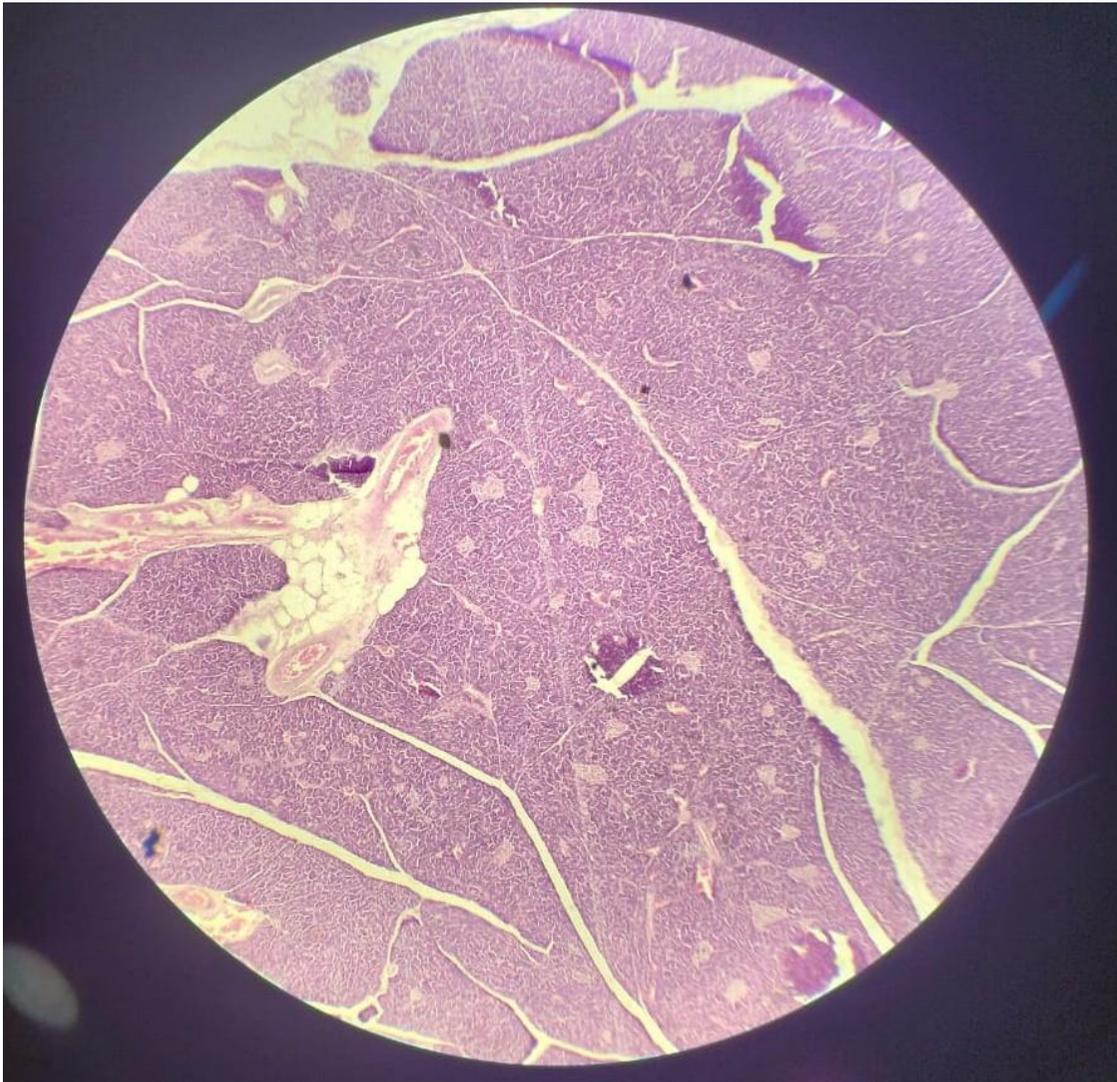

ovary



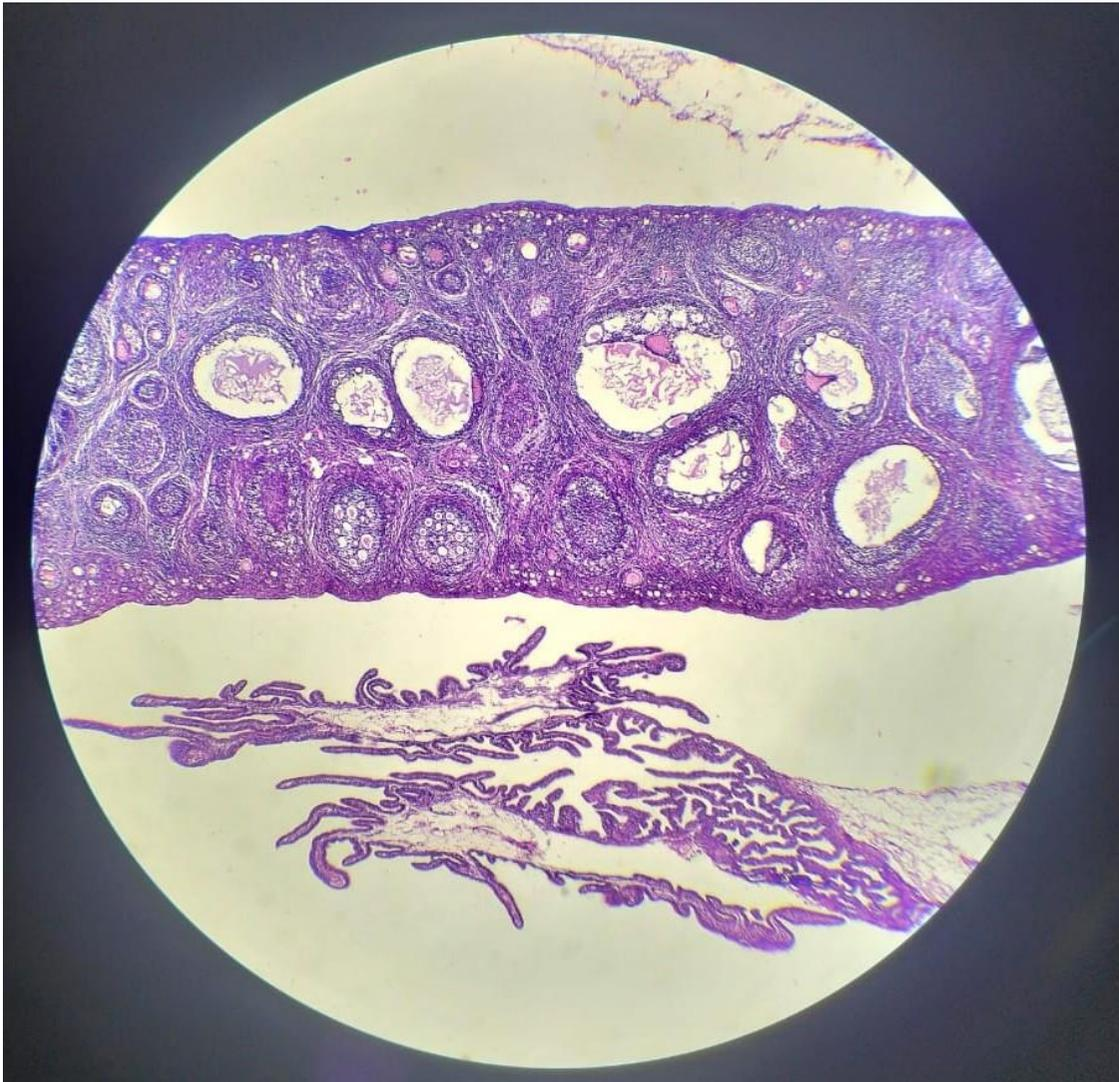

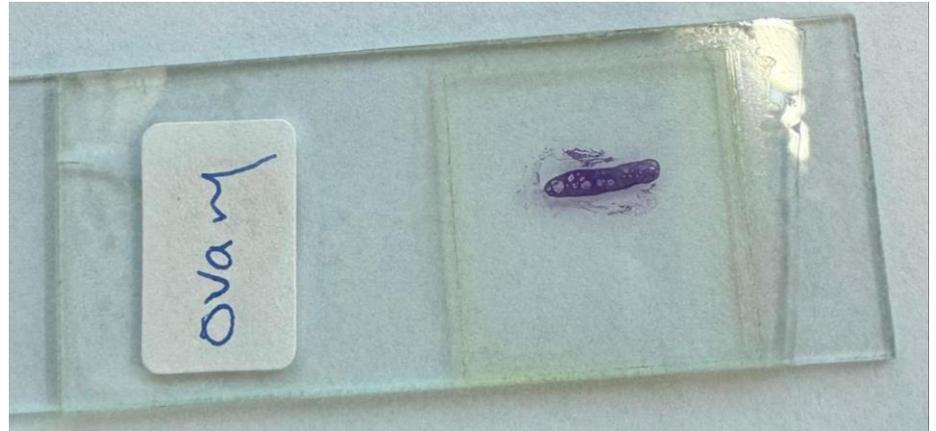

fallopian tube



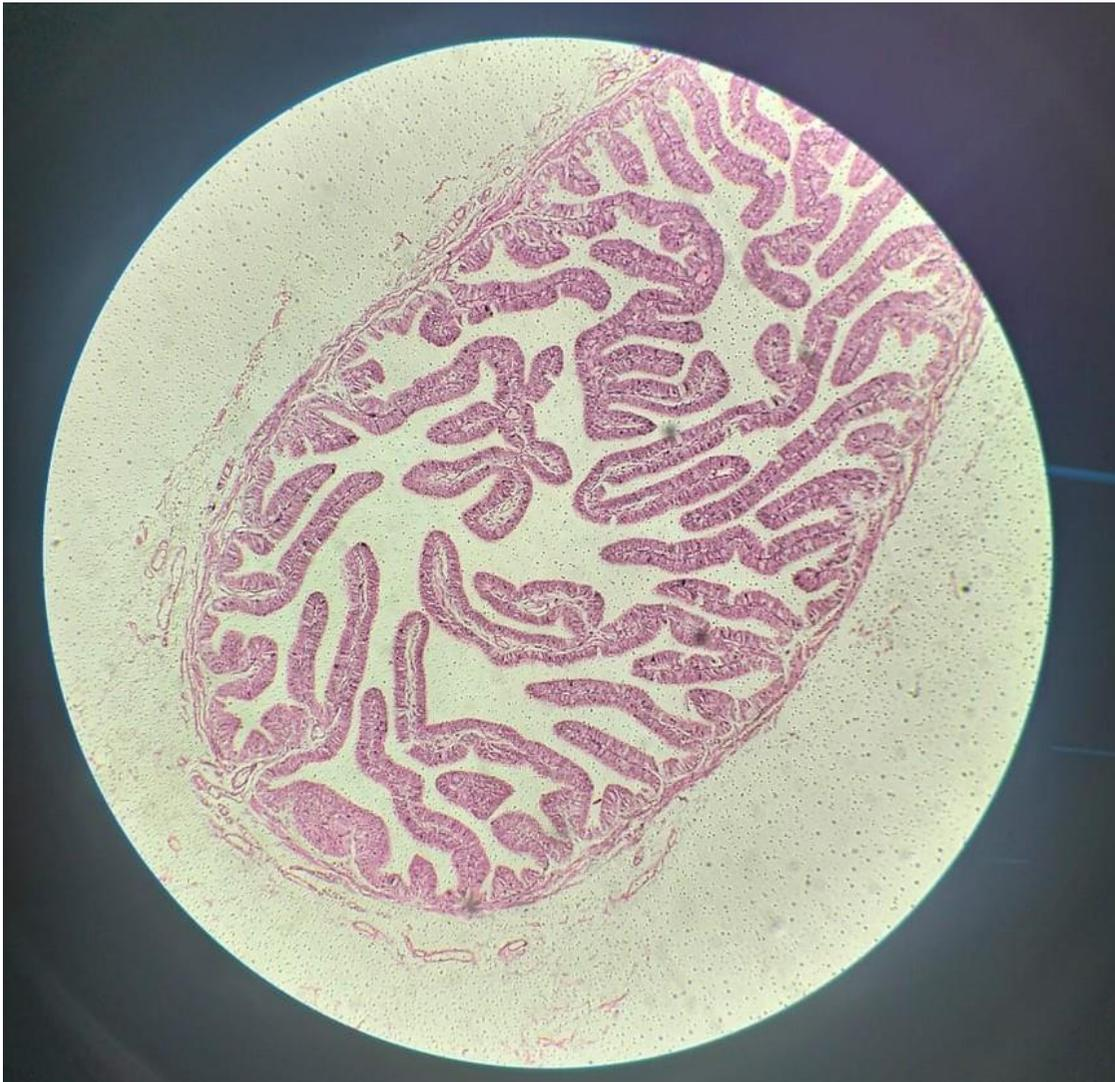

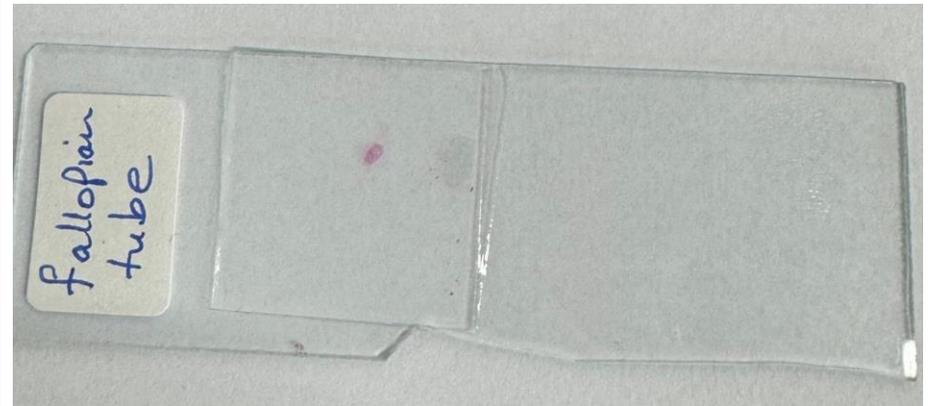

uterus



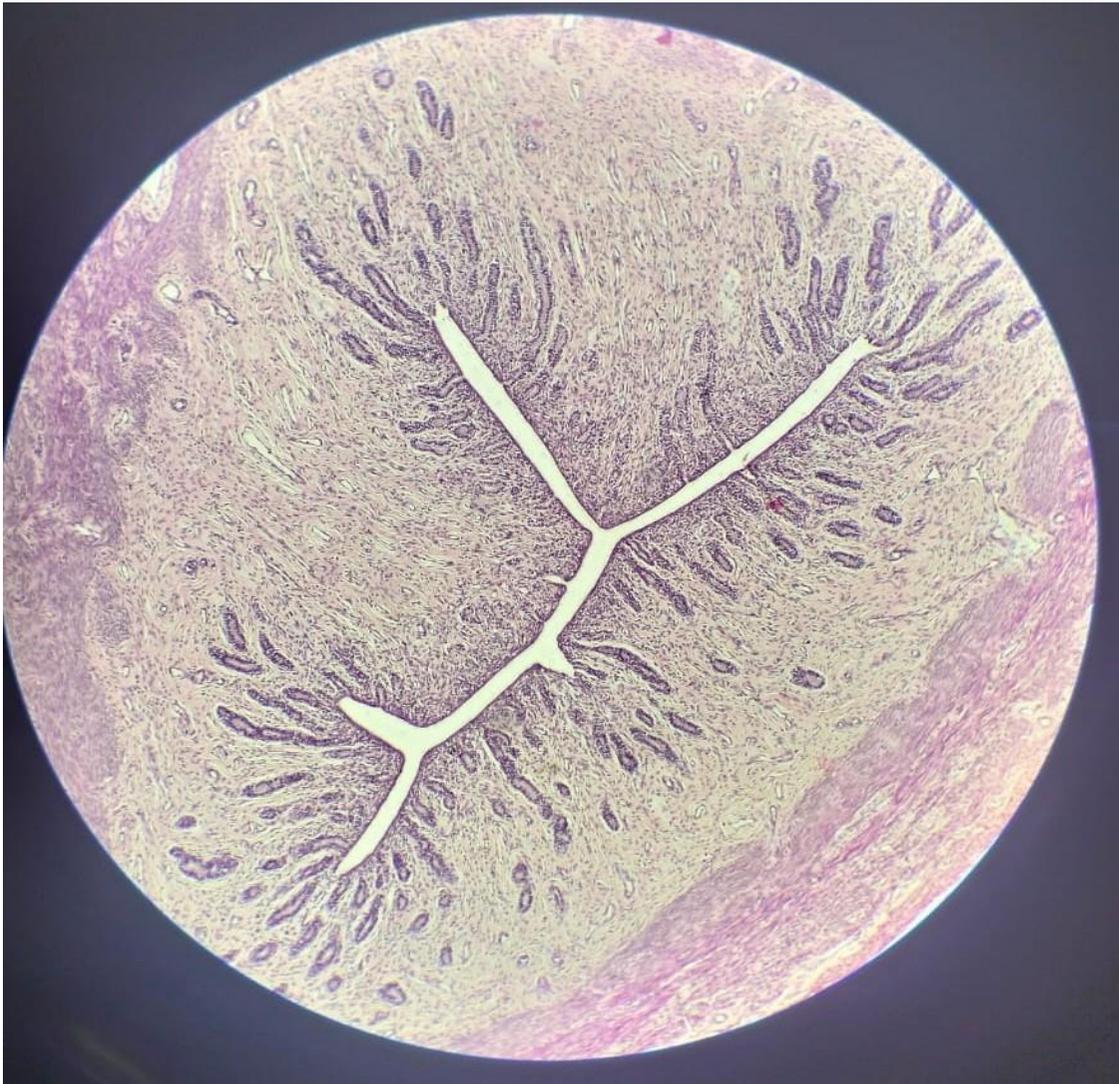

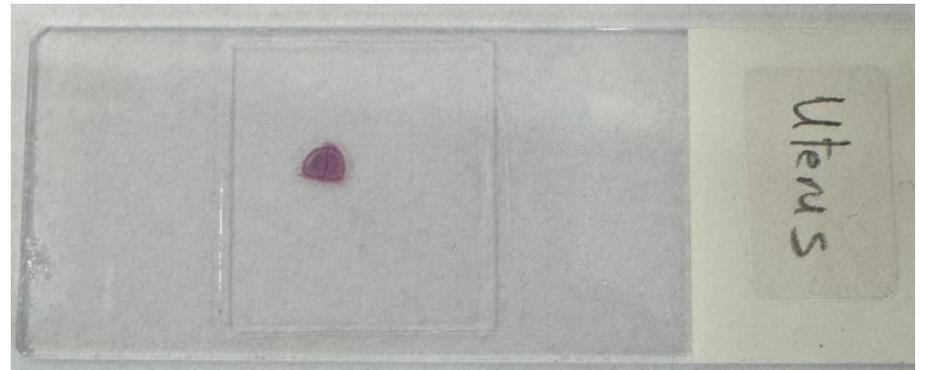

placenta



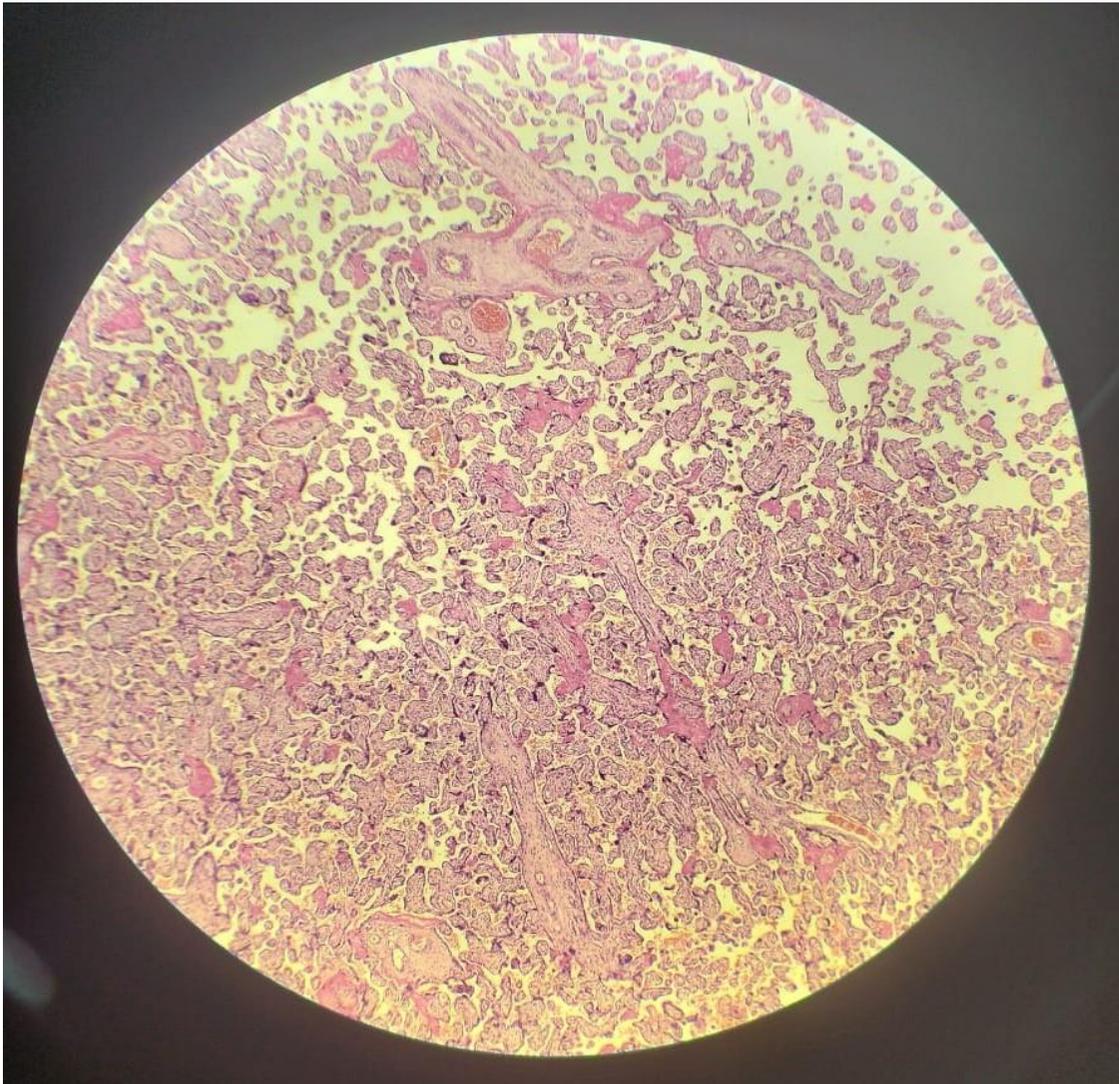

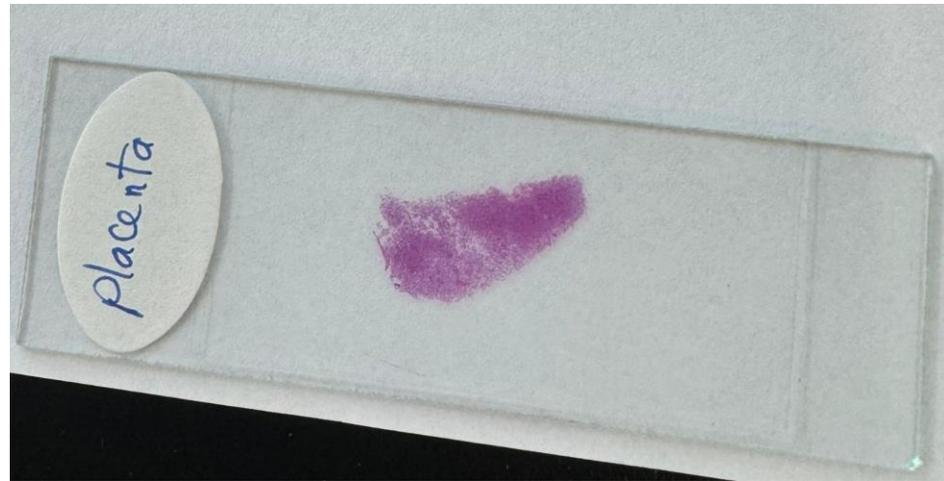

testis & epididymis



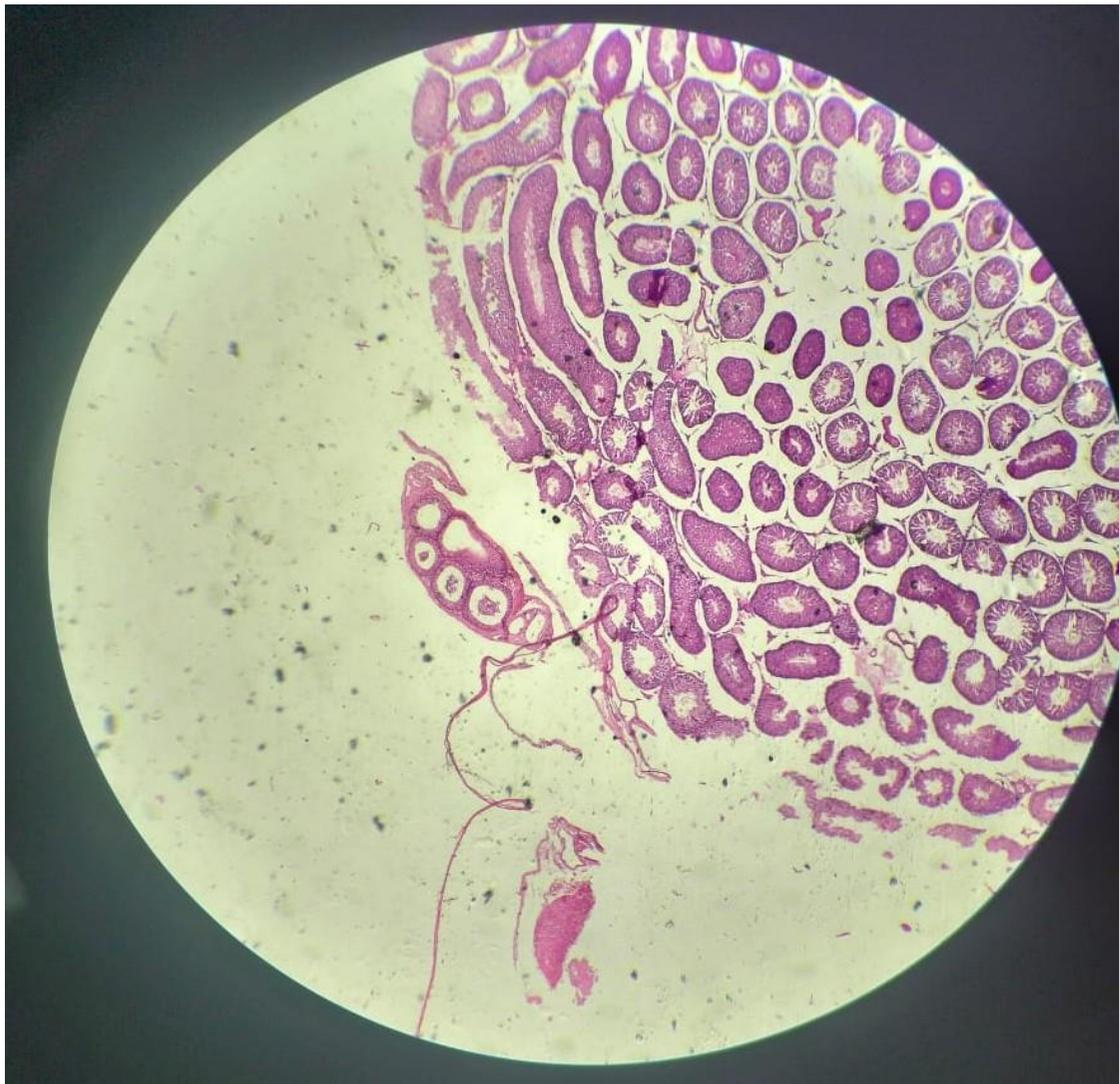

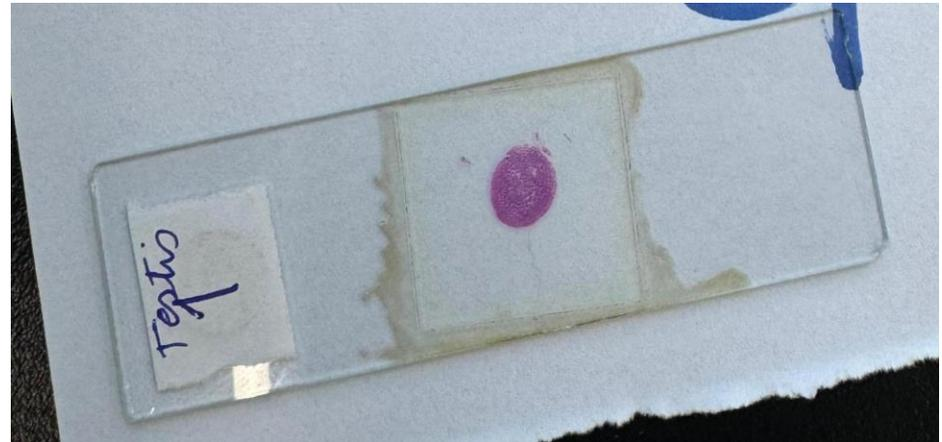

spermatic cord



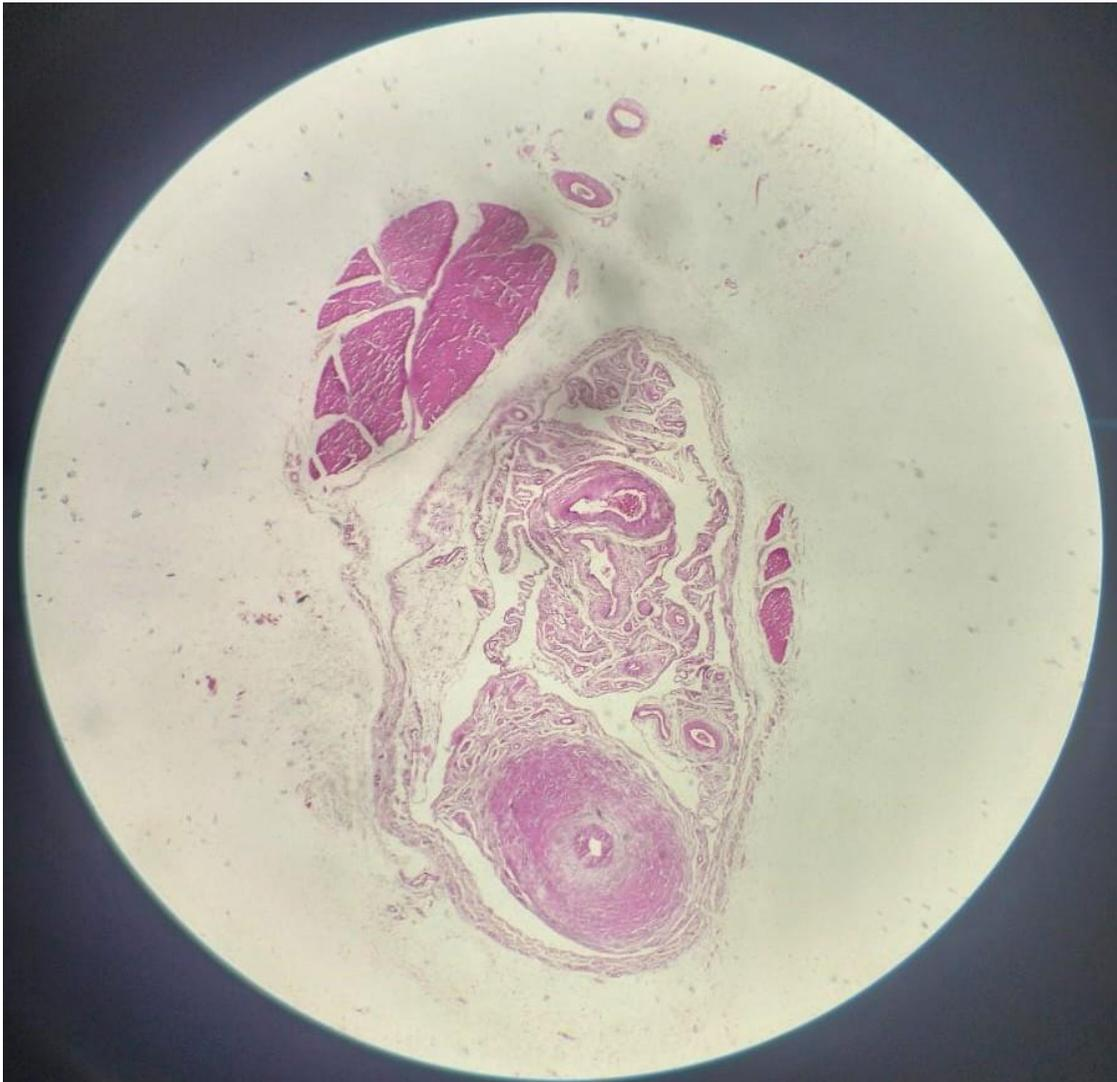

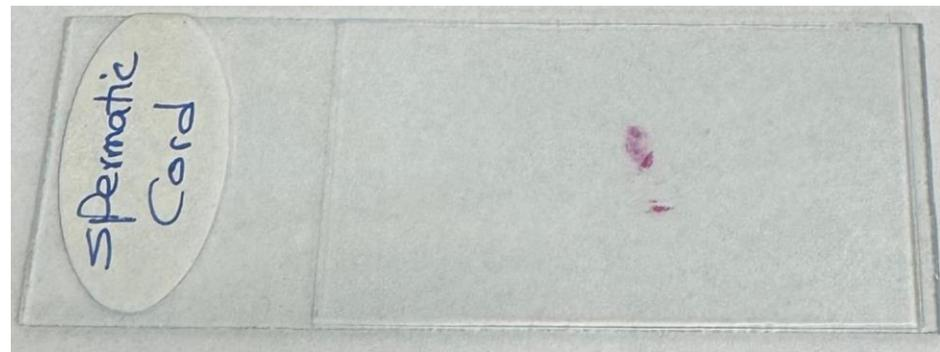

prostate gland

